BRIEF REPORT



Mind your head: two cases of mucosal metastasis of BRAF-mutated melanoma of the scalp

S. A. Koppes¹ • A. M. R. Schrader² · A. M. L. Jansen¹ · J. A. Rijken³ · A. M. Kamphuis⁴ · W. A. M. Blokx¹

Received: 15 March 2021 / Revised: 19 April 2021 / Accepted: 9 May 2021 / Published online: 17 June 2021 © The Author(s) 2021

Abstract

Mucosal melanomas are rare and only a small portion bear *BRAF* mutations while cutaneous melanomas have a much higher prevalence and often harbor *BRAF* mutations. We present two cases in which, after a malignant melanocytic mucosal lesion with a *BRAF* mutation was found, the primary cutaneous source was identified and clonality confirmed between the lesions. In both cases, primary lesions occurred on the scalp, an often-overlooked site. Both lesions showed signs of regression implying that in due time these lesions could have been fully regressed and might never have been detected. In that case, the metastatic mucosal lesion would erroneously be identified as a *BRAF*-mutated mucosal melanoma. These cases give warrant; a careful dermatological inspection should be instigated when confronted with a *BRAF*-mutated mucosal melanoma. We hypothesize that some *BRAF*-mutated mucosal melanomas might actually represent metastases of regressed cutaneous melanomas.

Keywords Melanoma · Mucosal melanoma · BRAF mutations · Oncologic genetics · Metastatic melanoma

Introduction

Mucosal melanoma is a rare variant of melanoma that occurs primarily in a mucosal site. Patients often present in a late stage of disease and survival is poor [1, 2]. Distinguishing primary mucosal melanoma from metastatic cutaneous melanoma to a mucosal site based on histology alone can be hard, if not impossible. Molecular analysis might help to differentiate as mucosal melanomas frequently harbor *KIT* or *NRAS* mutations and only rarely *BRAF* mutations, while *BRAF* mutations are common in primary cutaneous melanomas [3, 4]. Thus, when confronted with a *BRAF*-mutated mucosal melanoma, one should be wary of metastatic cutaneous melanoma and meticulously examine the skin of the patient. Herein, we report two patients with a

mucosal melanoma in which a *BRAF* mutation was identified, and in whom, only after thorough examination of the skin, eventually a primary cutaneous melanoma was found. In both cases, the cutaneous lesion was located on the hairbearing scalp and showed extensive regression.

Case 1

A 32-year-old female, with no prior medical history, presented with a unilateral nasal obstruction and a painful pressure-like feeling around the left eye. CT and MR imaging showed a mass in the left nasal cavity and maxillary sinus. FDG-PET scan showed multiple small lesions in both lungs and a lesion in the spine. A diagnostic nasal biopsy was performed. Microscopically the tissue comprised of mainly atypical cells with enlarged anisomorphic nuclei and focally shattered melanin pigment. The lesion showed S100 and SOX-10 expression and Melan-A (faintly). A melanoma diagnosis-either primary mucosal or metastatic-was made. Next-generation sequencing was performed which revealed a BRAF mutation (p.V600E) and a TERT promoter mutation. Before starting with nivolumab and ipilimumab, the patients' skin was examined in order to identify a possible primary skin melanoma. On the scalp, a small pigmented macula was identified and excised for further examination.

- Department of Pathology, University Medical Center Utrecht, Utrecht, The Netherlands
- Department of Pathology, Leiden University Medical Center, Leiden, The Netherlands
- Department of Head and Neck Surgical Oncology, University Medical Center Utrecht, Utrecht, The Netherlands
- Department of Medical Oncology, University Medical Center Utrecht Cancer Center, Utrecht, The Netherlands



S. A. Koppes s.a.koppes@amsterdamumc.nl

Histological examination showed a dermal nevus with a small cluster (diameter 0.8 mm) of atypical melanocytes (see Fig. 1). This cluster resided in a field of fibrosis and unlike the pre-existing dermal nevus, showed expression of PRAME (PReferentially expressed Antigen in MElanoma). Comparison of the two lesions using a SNP array demonstrated similar copy number variation patterns with a unique and identical breakpoint in chromosome 5. The additional aberrations in the nasal melanoma are attributed to tumor progression (see Fig. 2). The lesion of the scalp was therefore regarded as the primary (almost fully regressive) melanoma with metastases to the maxillary sinus and presumably also to the lungs and spine. In the first 6 weeks of treatment with nivolumab and ipilimumab, the patient showed fast tumor progression and therapy was switched to BRAF-MEK inhibition. This resulted in complete remission of the ossal metastasis in the spine and stable disease in the other sites. To achieve long term survival, the therapy was switched back to nivolumab and ipilimumab, with near complete response.

Case 2

A 32-year-old male underwent a polypectomy of a polypoid lesion of the esophagus, clinically suspect for a carcinoma. On microscopy, the mucosa and submucosa showed a highly cellular proliferation of epithelioid cells with cytonuclear atypia with a varying amount of pigment and a high mitotic index. The surface was largely ulcerated but also demonstrated an intra-epithelial component consisting of irregular nests and spread of atypical cells. The morphology and immune phenotype of the tumor cells (positive for Melan-A and S100) fitted with a diagnosis of a melanoma, either

Fig. 1 Case 1: (A) H&E stain of the skin lesion demonstrating a almost fully regressive melanoma; a small cluster of atypical melanocytes residing in a larger field of fibrosis (arrow) can be seen in the top right corner. These melanocytes showed strong immunohistochemical positivity for PReferentially expressed Antigen in MElanoma (PRAME, insert **B**). Macroscopically the lesion manifested as a small, slightly asymmetrical pigmented lesion on the scalp (C)

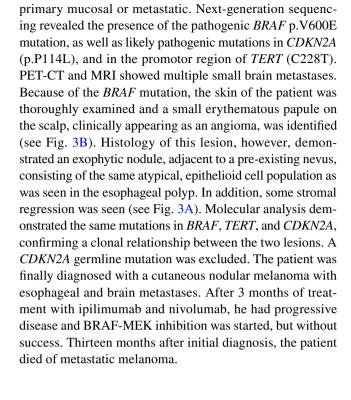

Discussion

In this report, we describe two patients with a malignant melanocytic lesion in a mucosal site in which *BRAF* p.V600E mutations were identified. Approximately 50% of the patients with cutaneous melanoma harbor *BRAF* mutations, while these are rare in mucosal melanoma. Curtin et al. reported *BRAF* mutations in only 3% of 38 patients with mucosal melanomas, and Beadling et al. could not detect any *BRAF* mutation in a study of 47 patients with

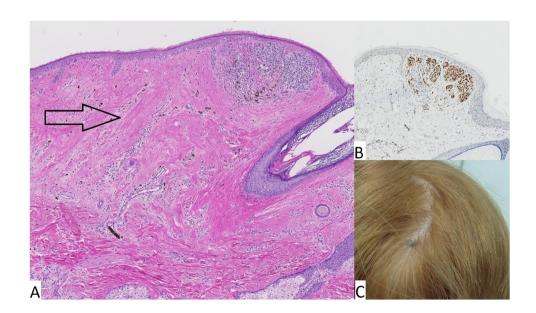



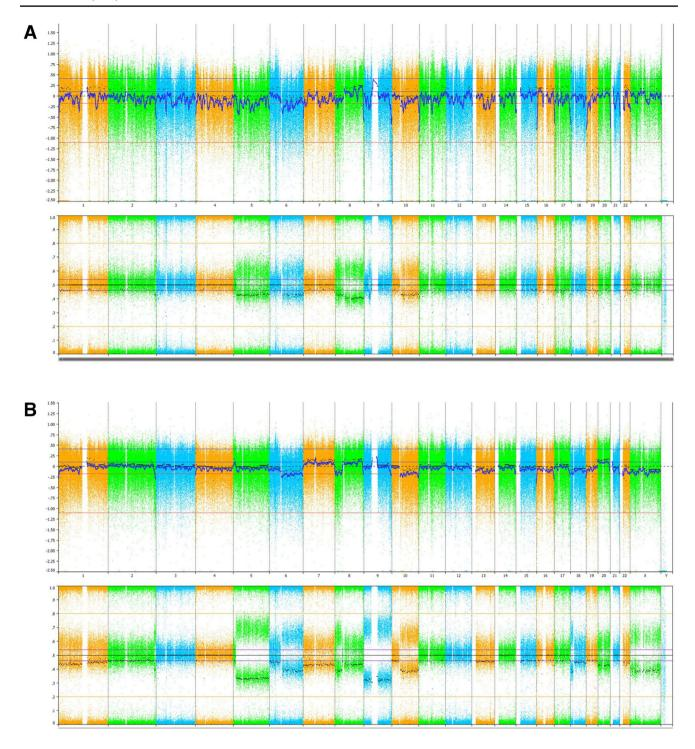

Fig. 2 Case 1: SNP array analysis of the atypical melanocytes in the skin (**A**) and the melanoma in the maxillary sinus (**B**). **A** Upper panel shows intensity (Log R Ratio) and lower panel shows B allele frequency (BAF). CNV analysis shows partial loss of 2q, partial copy number neutral LOH (CN-LOH) of chromosome 5, loss of chromosome 6q and 10q, CN-LOH of chromosome 8p, gain of chromosome 8q, and heterozygous loss of 9p21 (including CDKN2A). **B** Upper

panel shows intensity (Log R Ratio) and lower panel shows B allele frequency (BAF). CNV analysis shows CN-LOH of chromosome 1p, partial loss of chromosome 2q, partial CN-LOH of chromosome 5, loss of chromosome 6q, 8p, 10q, and 18p, trisomy of chromosome 7 and 20, gain of chromosome 8q, CN-LOH of chromosome 9, and monosomy of chromosome X



Fig. 3 Case 2: (A) H&E stain of a pedunculated melanoma with regressive changes. A pre-existing dermal nevus can be seen (single arrow) and under on the right can be seen and under the pedunculated lesion regressional changes are observed (double arrow). Macroscopically the lesion manifested on scalp, clinically appearing like an angioma (B)

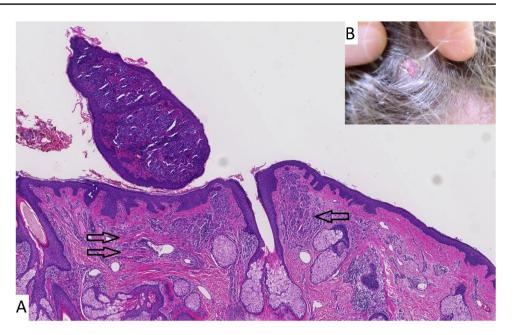

mucosal melanoma [5, 6]. Thus, when a *BRAF* mutation is identified in a malignant melanocytic mucosal lesion, one should always consider metastatic cutaneous melanoma.

As the two cases illustrate, identification of BRAF mutations not only offered our patients a systemic treatment option, but also initiated the search and identification of the primary (cutaneous) melanoma. In both cases, close examination of the patients' skin and thorough histological and immunohistochemistry investigation identified the primary melanoma on the hair-bearing scalp, a site which is hard to inspect and easily overlooked in general dermatological inspection. In addition, in both cases, the primary skin lesions showed clear histological signs of regression. Regression is a frequently encountered phenomenon in cutaneous melanoma and some studies showed a higher risk of lymph node and visceral metastasis in lesions with regression [7–9]. Identification of the primary site is of vital importance as it can influence treatment decisions; treatment of a patient with a primary mucosal melanoma without distant metastases often consists of surgery while systemic therapy should be considered for a patient with metastatic cutaneous melanoma [10]. We hypothesize that BRAF-mutated mucosal melanomas, which are often encountered at a late disease stage, could actually represent metastasis of fully regressed or never-detected cutaneous melanomas. Due to the time-delay, the initial cutaneous location might long be fully regressed and clinically undetectable, a phenomenon described in metastatic cutaneous melanoma [11]. This hypothesis should be the subject of further research as this cannot be concluded on the basis of these two cases. The primary melanoma in our first patient was almost fully regressed, could only be diagnosed after multiple sections, and measured only 0.8 mm in diameter. The cutaneous lesion in our second patient was only removed because of the *BRAF* mutation in the patient's mucosal melanoma instigated thorough dermatological investigation. Both primary lesions could easily have been missed and thus the mucosal lesion would erroneously be regarded as a primary *BRAF*-mutated mucosal melanoma.

In short, these cases teach us that *BRAF* mutations in malignant melanocytic mucosal lesions should instigate thorough clinical and histopathological investigation of skin lesions as primary lesions can easily be overlooked. In addition, one should remain critical when a malignant melanocytic mucosal lesion harbors a *BRAF* mutation and no primary skin lesion can be found as the primary cutaneous lesions can undergo complete regression and could therefore remain undetectable.

Author contribution All authors contributed to the drafting of this article. In addition, SAK produced the images except for Fig. 2 which was produced by AMLJ. SAK drafted the "Introduction," "Case 1," and the "Discussion" sections and co-organized the production of this work. AMR drafted the "Introduction," "Case 2," and "Discussion" sections. AMK contributed to the drafting of "Case 1," "Case 2," and the "Discussion" sections. JAR contributed to the drafting of "Case 1" and the "Discussion" sections. AMLJ contributed to the drafting of "Case 1," "Case 2," and "Discussion" sections and Fig. 2. WAMB contributed to the drafting of the "Introduction" section, diagnosis and report of "Case 1" and "Case 2" sections, the "Discussion" section, and co-organized the production of this work.

Declarations

Ethics approval The study complies with ethical standards according to the Declaration of Helsinki and the standards of the collaborating institutions.



Conflict of interest The authors declare no competing interests.

Open Access This article is licensed under a Creative Commons Attribution 4.0 International License, which permits use, sharing, adaptation, distribution and reproduction in any medium or format, as long as you give appropriate credit to the original author(s) and the source, provide a link to the Creative Commons licence, and indicate if changes were made. The images or other third party material in this article are included in the article's Creative Commons licence, unless indicated otherwise in a credit line to the material. If material is not included in the article's Creative Commons licence and your intended use is not permitted by statutory regulation or exceeds the permitted use, you will need to obtain permission directly from the copyright holder. To view a copy of this licence, visit http://creativecommons.org/licenses/by/4.0/.

References

- Bishop KD, Olszewski AJ (2014) Epidemiology and survival outcomes of ocular and mucosal melanomas: a population-based analysis. Int J Cancer 134(12):2961–2971. https://doi.org/10. 1002/ijc.28625
- Tsao H, Atkins MB, Sober AJ (2004) Management of cutaneous melanoma. N Engl J Med 351(10):998–1012. https://doi.org/10. 1056/NEJMra041245
- Lyu J, Wu Y, Li C, Wang R, Song H, Ren G, Guo W (2016) Mutation scanning of BRAF, NRAS, KIT, and GNAQ/GNA11 in oral mucosal melanoma: a study of 57 cases. J Oral Pathol Med 45(4):295–301. https://doi.org/10.1111/jop.12358
- Elder DE, Scolyer RA, Willemze R (2018) WHO classification of skin tumours 4th edition. International Agency for Research on Cancer (IARC)
- Beadling C, Jacobson-Dunlop E, Hodi FS, Le C, Warrick A, Patterson J, Town A, Harlow A, Cruz F 3rd, Azar S, Rubin BP, Muller S, West R, Heinrich MC, Corless CL (2008) KIT gene

- mutations and copy number in melanoma subtypes. Clin Cancer Res 14(21):6821–6828. https://doi.org/10.1158/1078-0432. CCR-08-0575
- Curtin JA, Busam K, Pinkel D, Bastian BC (2006) Somatic activation of KIT in distinct subtypes of melanoma. J Clin Oncol 24(26):4340–4346. https://doi.org/10.1200/JCO.2006.06.2984
- Ribero S, Moscarella E, Ferrara G, Piana S, Argenziano G, Longo C (2016) Regression in cutaneous melanoma: a comprehensive review from diagnosis to prognosis. J Eur Acad Dermatol Venereol 30(12):2030–2037. https://doi.org/10.1111/jdv.13815
- Aung PP, Nagarajan P, Prieto VG (2017) Regression in primary cutaneous melanoma: etiopathogenesis and clinical significance. Lab Invest. https://doi.org/10.1038/labinvest.2017.8
- Guitart J, Lowe L, Piepkorn M, Prieto VG, Rabkin MS, Ronan SG, Shea CR, Tron VA, White W, Barnhill RL (2002) Histological characteristics of metastasizing thin melanomas: a case-control study of 43 cases. Arch Dermatol 138(5):603–608. https://doi.org/ 10.1001/archderm.138.5.603
- D'Angelo SP, Larkin J, Sosman JA, Lebbe C, Brady B, Neyns B, Schmidt H, Hassel JC, Hodi FS, Lorigan P, Savage KJ, Miller WH Jr, Mohr P, Marquez-Rodas I, Charles J, Kaatz M, Sznol M, Weber JS, Shoushtari AN, Ruisi M, Jiang J, Wolchok JD (2017) Efficacy and safety of nivolumab alone or in combination with ipilimumab in patients with mucosal melanoma: a pooled analysis. J Clin Oncol 35(2):226–235. https://doi.org/10.1200/JCO.2016. 67 9258
- Khosravi H, Akabane AL, Alloo A, Nazarian RM, Boland GM (2016) Metastatic melanoma with spontaneous complete regression of a thick primary lesion. JAAD Case Rep 2(6):439–441. https://doi.org/10.1016/j.jdcr.2016.09.011

Publisher's Note Springer Nature remains neutral with regard to jurisdictional claims in published maps and institutional affiliations.

