

ORIGINAL RESEARCH

Open Access



Direct comparison of [^{11}C] choline and [^{18}F] FET PET to detect glioma infiltration: a diagnostic accuracy study in eight patients

Niels Verburg¹ , Thomas Koopman² , Maqsood Yaqub², Otto S. Hoekstra² , Adriaan A. Lammertsma² , Lothar A. Schwarte³ , Frederik Barkhof^{2,4} , Petra J. W. Pouwels² , Jan J. Heimans⁵ , Jaap C. Reijneveld⁵ , Annemieke J. M. Rozemuller⁶ , William P. Vandertop¹ , Pieter Wesseling^{6,7} , Ronald Boellaard² and Philip C. de Witt Hamer^{1*}

Abstract

Background: Positron emission tomography (PET) is increasingly used to guide local treatment in glioma. The purpose of this study was a direct comparison of two potential tracers for detecting glioma infiltration, O-(2-[^{18}F]-fluoroethyl)-L-tyrosine ([^{18}F] FET) and [^{11}C] choline.

Methods: Eight consecutive patients with newly diagnosed diffuse glioma underwent dynamic [^{11}C] choline and [^{18}F] FET PET scans. Preceding craniotomy, multiple stereotactic biopsies were obtained from regions inside and outside PET abnormalities. Biopsies were assessed independently for tumour presence by two neuropathologists. Imaging measurements were derived at the biopsy locations from 10 to 40 min [^{11}C] choline and 20–40, 40–60 and 60–90 min [^{18}F] FET intervals, as standardized uptake value (SUV) and tumour-to-brain ratio (TBR). Diagnostic accuracies of both tracers were compared using receiver operating characteristic analysis and generalized linear mixed modelling with consensus histopathological assessment as reference.

Results: Of the 74 biopsies, 54 (73%) contained tumour. [^{11}C] choline SUV and [^{18}F] FET SUV and TBR at all intervals were higher in tumour than in normal samples. For [^{18}F] FET, the diagnostic accuracy of TBR was higher than that of SUV for intervals 40–60 min (area under the curve: 0.88 versus 0.81, $p = 0.026$) and 60–90 min (0.90 versus 0.81, $p = 0.047$). The diagnostic accuracy of [^{18}F] FET TBR 60–90 min was higher than that of [^{11}C] choline SUV 20–40 min (0.87 versus 0.67, $p = 0.005$).

Conclusions: [^{18}F] FET was more accurate than [^{11}C] choline for detecting glioma infiltration. Highest accuracy was found for [^{18}F] FET TBR for the interval 60–90 min post-injection.

Keywords: Glioma, [^{18}F] FET, [^{11}C] choline, Diagnostic accuracy, Biopsy

Background

MRI-guided resection is the first step in multimodality treatment of diffuse gliomas [1]. The accuracy of standard T2, fluid-attenuated inversion recovery (FLAIR), and T1 contrast-enhanced weighted MRI sequences, currently used in clinical practice, [2] to detect glioma infiltration is low [3–6]. In a recent meta-analysis, the diagnostic accuracy of

T1 contrast-enhanced weighted MRI sequences to identify high-glioma infiltration was lower than [11C-methyl]-methionine (^{11}C -MET) PET [7]. This is in line with the Response Assessment in Neuro-Oncology (RANO) working group that recommends amino acid PET tracers to delineate glioma extent, [8] based on two studies in which ^{11}C -MET and ^{18}F -2-fluoro-2-deoxyglucose were directly compared [9, 10] and more indirect evidence such as extension of PET-based tumour volumes outside MRI abnormalities [11]. The most frequently used amino acid tracers are ^{11}C -MET and O-(2-[^{18}F]-fluoroethyl)-

* Correspondence: p.dewitthamer@vumc.nl

¹Neurosurgical Center Amsterdam, Brain Tumour Center Amsterdam, Amsterdam UMC, location VUmc, De Boelelaan 1117, 1081 HV Amsterdam, The Netherlands

Full list of author information is available at the end of the article

L-tyrosine (^{18}F FET), due to its longer half-life omitting the need for an on-site cyclotron.

Choline is a well-established tracer of phospholipid metabolism and cell membrane synthesis, [12–14] although sparsely studied in untreated glioma [15–18]. Gliomas demonstrate similar uptake of the choline tracers ^{11}C choline and ^{18}F -choline, [15] which is very low in normal brain compared with other tracers, potentially providing better contrast between normal brain and glioma [16, 19]. A dependency between choline uptake and blood-brain barrier (BBB) integrity has been described [20, 21]. On the other hand, similar relationships for tracer uptake and BBB integrity have been described for choline tracers and ^{18}F FET [22]. To the best of our knowledge, no study has directly compared a choline tracer with ^{18}F FET PET for the detection of glioma infiltration.

Therefore, we set out to compare the diagnostic accuracy of ^{11}C choline and ^{18}F FET PET in quantitative maps to detect glioma infiltration using co-registered multi-region stereotactic biopsies as reference.

Methods

Patients

The design of this prospective single-centre study (Amsterdam UMC, Amsterdam, the Netherlands) is described elsewhere [23]. Eight consecutive adults with a newly diagnosed supratentorial suspected diffuse glioma were included between September 2014 and March 2016. The indication for resective surgery was confirmed by the institutional multidisciplinary neuro-oncology tumour board. The eventual diagnoses proved to be two IDH1-mutated astrocytomas (WHO grade II), one IDH1-mutated 1p/19q-codeleted oligodendroglioma (grade II), one IDH1-mutated glioblastoma (grade IV) and three IDH1-wildtype glioblastomas (grade IV). Patient characteristics are presented in Table 1.

The study protocol was approved by the Medical Ethics Committee of the Amsterdam UMC, VU University Medical Centre, and registered in the Dutch National Trial Register (<https://www.trialregister.nl/trial/5205>, unique

identifier NTR5354). Informed consent was obtained from all individual participants included in the study.

PET protocol

Both dynamic scan protocol and pharmacokinetic modelling of ^{18}F FET have been described elsewhere [24]. Patients were required to fast for at least 4 h prior to undergoing the imaging protocol. Both ^{11}C choline and ^{18}F FET dynamic PET scans were acquired in list mode on either a Gemini TF-64 PET/CT or an Ingenuity TF PET/CT (Philips Healthcare, Best, the Netherlands), using the same scanner for each patient. Each scan started with a low-dose CT scan (30 mAs, 120 kVp) for attenuation and scatter correction purposes. Next, a 40-min dynamic scan was acquired after an intravenously injected bolus of 200 MBq ^{11}C choline. Four hours after ^{11}C choline administration, a second, 90-min dynamic scan was acquired after a bolus of 200 MBq ^{18}F FET. The list mode data were rebinned into 22 time frames for ^{11}C choline (1 × 10, 4 × 5, 2 × 10, 2 × 20, 4 × 30, 4 × 60, 1 × 150, 2 × 300, 2 × 600 s) and 22 time frames for ^{18}F FET (1 × 15, 3 × 5, 3 × 10, 4 × 60, 2 × 150, 2 × 300, 7 × 600 s). All frames were reconstructed into images with an isotropic voxel size of $2 \times 2 \times 2 \text{ mm}^3$ using the line-of-response row-action maximum likelihood algorithm which was used for the Gemini and the “BLOB-OS-TF” algorithm for the Ingenuity. Each scan was checked and corrected for movement, if necessary, using the method described previously [24]. Maps of standardized uptake value (SUV) were normalized in activity concentrations using the injected dose per kilogram of body weight. Tumour-to-brain ratios (TBR) were calculated with a contralateral reference region, a spherical volume with a radius of 14 mm placed in the middle of the contralateral brain region. SUV and TBR were summarized for ^{11}C choline uptake between 10 and 40 min and for ^{18}F FET uptake between 20 and 40, 40–60 and 60–90 min. These intervals were chosen after visual inspection of the time-activity curves of both tracers. The reconstructions were based on static intervals for both tracers, because we demonstrated that static and dynamic parameters are

Table 1 Patient characteristics

Patient no.	Age (year)	Sex	Histology	WHO grade	IDH status	MGMT status	Lesion site	PET tracers	Biopsies
1	28	Female	Glioblastoma	IV	Mutant	Methylated	Left Frontal	^{11}C -choline	8
2	66	Male	Glioblastoma	IV	Wildtype	Methylated	Right Frontal	^{18}F -FET	8
3	37	Male	Astrocytoma	II	Mutant	Methylated	Right Frontal	Both	9
4	38	Female	Glioblastoma	IV	Mutant	Methylated	Left Frontal	Both	12
5	24	Male	Oligodendroglioma	II	Mutant	Methylated	Right Parietal	Both	8
6	21	Male	Astrocytoma	II	Mutant	Methylated	Left Temporal	Both	8
7	58	Male	Glioblastoma	IV	Wildtype	Unmethylated	Left Parietal	Both	9
8	55	Female	Glioblastoma	IV	Wildtype	Methylated	Right Parietal	Both	12

quantitatively comparable in [^{18}F] FET PET [24] and full kinetic analysis of choline is difficult due to the fast metabolism [25]. This resulted in two [^{11}C] choline maps (SUV and TBR at 10–40 min) and six [^{18}F] FET maps (SUV and TBR each at three intervals).

MRI protocol

The MR-sequences were acquired on an Achieva 3.0 T MR-scanner (Philips), equipped with the standard head coil. Each patient was scanned with a sagittal 3D fluid attenuated inversion recovery (FLAIR) sequence (TR/TE/TI (inversion time) 4800/279/1650 ms acquired voxel size $1.12 \times 1.12 \times 1.12$ mm, reconstructed voxel size $1.04 \times 1.04 \times 0.56$ mm) and a sagittal 3D T1-weighted gadolinium-enhanced (T1G) sequence (TR/TE/TI/flip angle 7/3/950 ms/12°, acquired voxel size $0.98 \times 0.98 \times 1.00$ mm, reconstructed voxel size $0.89 \times 0.89 \times 1.00$ mm).

Stereotactic biopsy procedure

The [^{11}C] choline SUV 10–40 min, [^{18}F] FET SUV 20–40 min and MRI FLAIR scan were rigidly registered to the T1G MRI (iPlan 3.0, Brainlab) and used to plan a maximum of 12 sample locations along three biopsy trajectories, avoiding vascular structures and regions related

with function. Preceding the craniotomy, samples were obtained multiple regions using a previously described stereotactic procedure [26]. Biopsy sample coordinates were recorded for each imaging modality.

Histopathology

Samples were formalin-fixed paraffin-embedded and stained using haematoxylin and eosin (HE) and Ki-67, p53 and IDH1 R132H mutation immunohistochemistry. Two expert neuropathologists independently and in consensus classified tumour presence or absence for each sample, while blinded for the imaging results, the patient's diagnosis, and the correlations between samples. All patients had a histopathological diagnosis according to WHO 2016 criteria [27].

Statistical analysis

The index tests of the receiver operating characteristic (ROC) analysis were the intensities in the PET maps. The reference test was tumour presence in consensus between neuropathologists. Image intensities were summarized for a 1-cm^3 region of interest (ROI), containing 125 voxels, centred at the biopsy sample coordinates (FSL, version 5.0.9, FMRIB Software Library, Analysis Group) using the 90th percentile. Missing data were

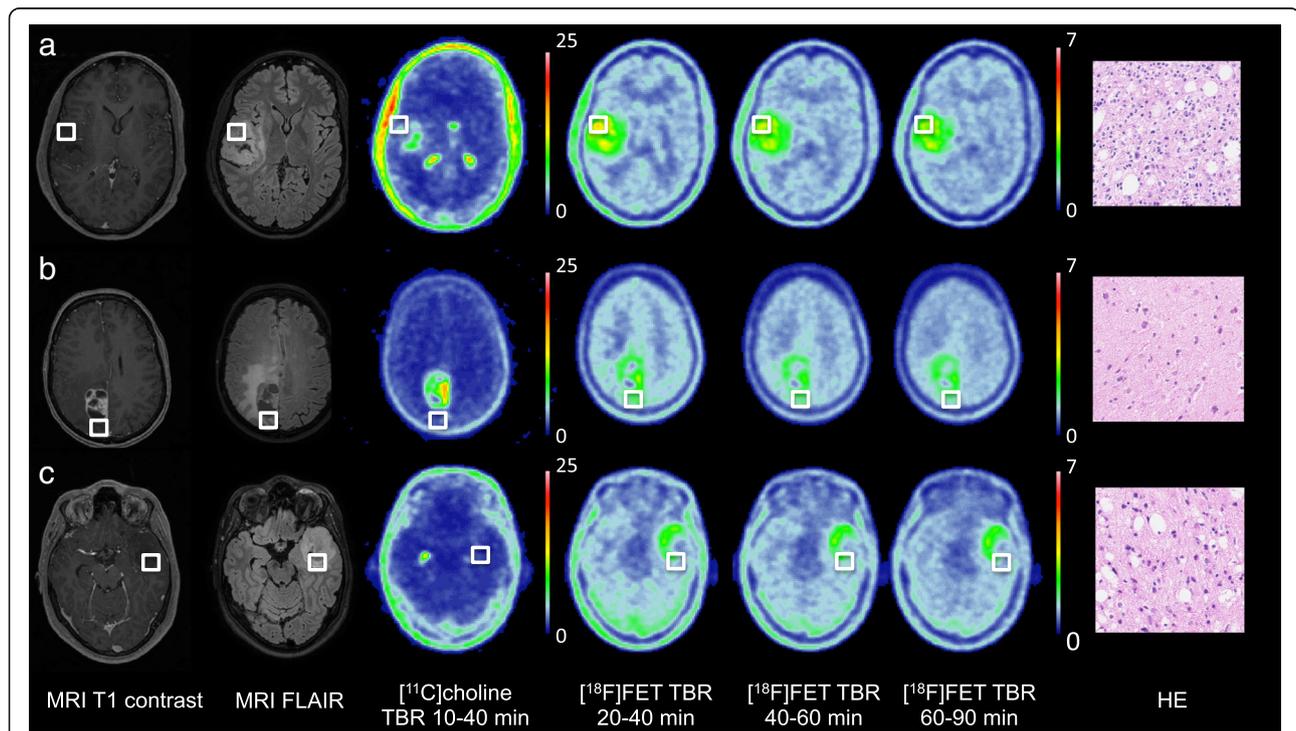

Fig. 1 Examples of [^{11}C] choline and [^{18}F] FET PET scans with biopsy location (green square) and corresponding histology. **a** 24-year-old male patient with an IDH1-mutated 1p/19q-codeleted WHO grade II oligodendroglioma with a biopsy sample of clear histological tumour presence. **b** A 55-year-old female patient with an IDH1-wildtype glioblastoma with in this biopsy sample subtle histological tumour presence in the form of dispersed pleomorphic nuclei. **c** 21-year-old male patient with an IDH1-mutated grade II astrocytoma with a biopsy sample of clear histological tumour presence without visual [^{11}C] choline uptake. HE = haematoxylin and eosin staining, both = [^{11}C] choline and [^{18}F] FET PET

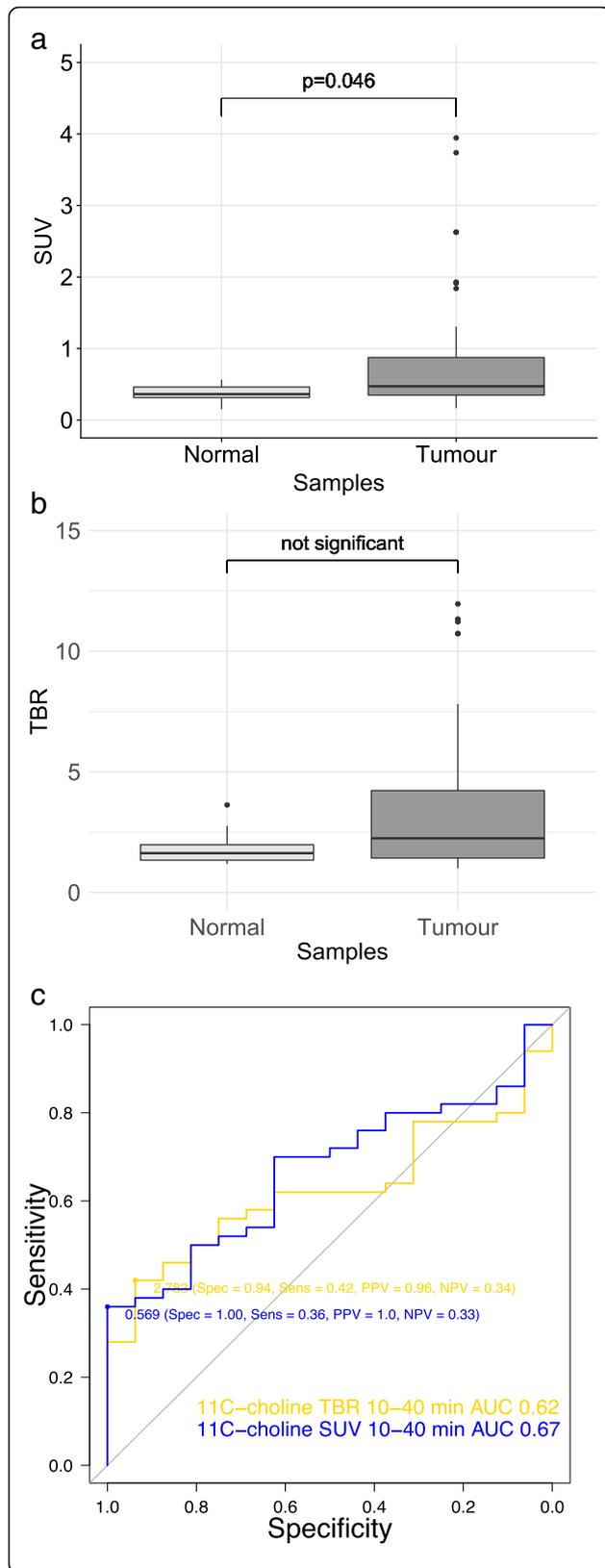

Fig. 2 Comparison of ^{18}F FET PET maps: **a** Boxplot of ^{18}F FET standardized uptake values and tumour-to-brain ratios at 20–40, 40–60 and 60–90 min for normal (light grey) and tumour (dark grey) samples. Receiver operating characteristics curves for **b** standardized uptake values (dotted line) and **c** tumour-to-brain ratios (line) at 20–40 min (blue), 40–60 min (red) and 60–90 min (yellow) to detect tumour presence

omitted from analysis. Summarized intensities of each map were compared between histologically normal and tumour sample locations using two-sided Mann-Whitney *U* tests. The area under the ROC curve (AUC) with 95% confidence intervals (95% CI) and optimal cut-off with sensitivity, specificity, positive (PPV), and negative predictive values (NPV) were calculated for all maps (R package ‘pROC’, version 1.10.0). The AUCs were compared using a nonparametric analysis of clustered binary data, which corrects for the within-patient correlation of the samples [28]. Tumour presence was modelled as independent binary variable from imaging intensities by generalized linear mixed regression with logit link (R package ‘lme4’, version 1.1–13). Patient identification was included as random effect to account for within-patient correlation of the samples. Models were compared using the Akaike Information Criterion [29]. *P* values of less than 0.05 were considered significant. Subgroup analyses of high- and low-grade glioma were performed. All statistical analyses were performed using R (version 3.3.2, R Foundation). R. The study was conducted in accordance with the Standards for Reporting of Diagnostic Accuracy Studies statement (Additional file 1) [30].

Results

Two patients with a high-grade glioma were scanned with only one tracer due to insufficient ^{11}C choline and low-quality yield of ^{18}F FET. Visual inspection showed absence of ^{11}C choline uptake in patients three and six (Fig. 1c), both with an IDH1-mutated astrocytoma (WHO grade II). All patients displayed clear ^{18}F FET uptake. Median time between PET scan and surgery was 6.5 days (range 2–12).

A total of 74 biopsy samples were acquired, with a median of 8.5 samples (range 8–12) per patient of which 54 (73%) were classified as tumour and 20 (27%) as normal. In the 49 samples of high-grade gliomas, 32 (65%) were classified as tumour and 17 (35%) as normal. In the 25 samples of low-grade gliomas, 22 (88%) were classified as tumour and 3 (12%) as normal. Of the 66 samples with ^{11}C choline data, 50 (76%) were classified as tumour and 16 (24%) as normal. In the 41 samples of high-grade gliomas, 28 (68%) were classified as tumour and 13 (32%) as normal. Of the 66 samples with ^{18}F FET data, 49 (74%) were classified as tumour and 17

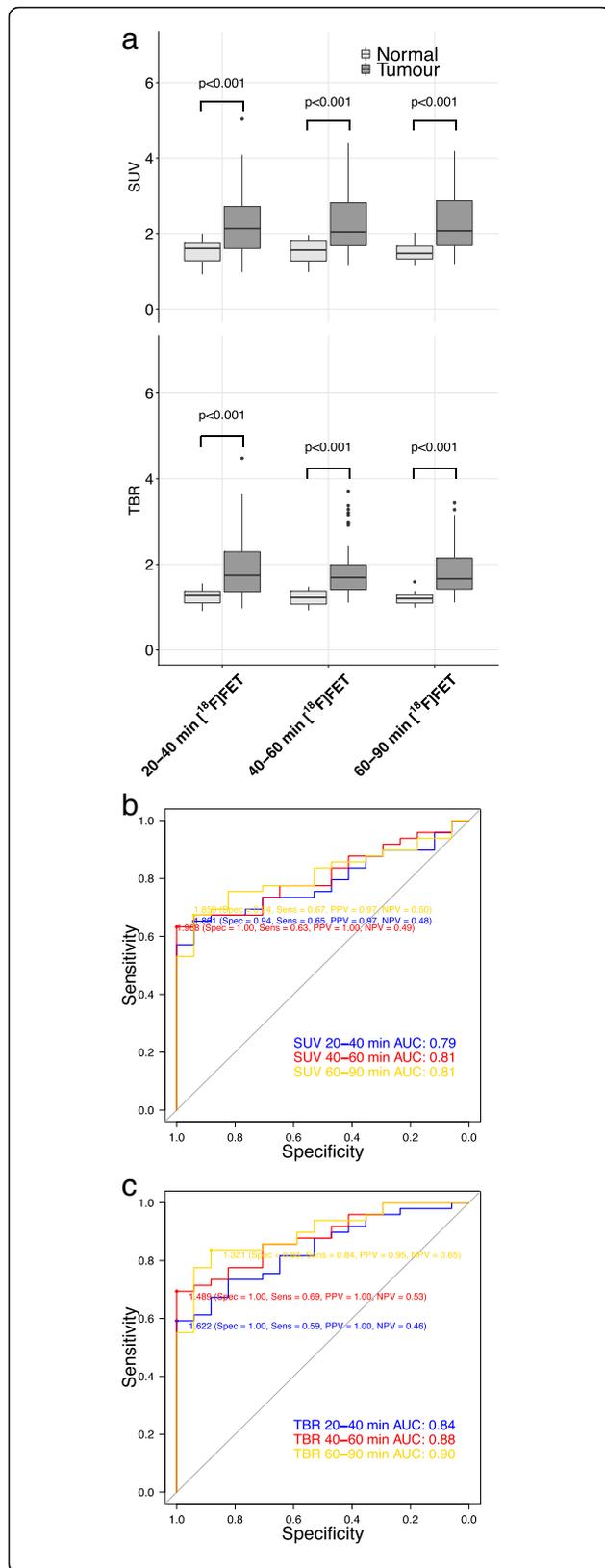

Fig. 3 Comparison of [¹⁸F] FET PET maps: **a** Boxplot of [¹⁸F] FET standardized uptake values and tumour-to-brain ratios at 20–40, 40–60 and 60–90 min for normal (light grey) and tumour (dark grey) samples. **b** Receiver operating characteristics curves for standardized uptake values (dotted line) and **c** tumour-to-brain ratios (line) at 20–40 min (blue), 40–60 min (red) and 60–90 min (yellow) to detect tumour presence

(26%) as normal. In the 41 samples high-grade gliomas, 27 (66%) were classified as tumour and 14 (34%) as normal. Representative examples of the imaging and histology are shown in Fig. 1. No biopsy-related complications occurred.

Comparison of [¹¹C] choline PET standardized uptake values and tumour-to-brain ratios

SUV was significantly higher in tumour samples than in normal samples, and no difference was observed for TBR between tumour samples and normal samples (Fig. 2a). In high-grade gliomas, both SUV and TBR were significantly higher in tumour samples than in normal samples (Additional file 2A). In low-grade gliomas, no difference was observed for SUV and TBR between tumour and normal samples (Additional file 3A). The diagnostic accuracy for SUV and TBR for [¹¹C] choline PET measurements to detect tumour presence was similar (AUC (95% CI): 0.67 (0.51–0.83) versus 0.63 (0.37–0.88), not significant) (Fig. 2b). In high-grade gliomas, diagnostic accuracy of SUV and TBR were similar (0.76 (0.56–0.96) versus 0.73 (0.47–1.00), not significant) (Additional file 2B). In low-grade gliomas, diagnostic accuracy of SUV was higher than that of TBR (0.77 (0.39–1.00) versus 0.61 (0.27–0.94), *p* < 0.001) (Additional file 3B). Based on the significant difference in uptake between tumour and normal samples, we used [¹¹C] choline PET SUV for further analyses to compare with [¹⁸F] FET.

Comparison of [¹⁸F] FET PET standardized uptake values and tumour-to-brain ratios at 20–40, 40–60 and 60–90 min

The SUV and TBR of all intervals were higher in tumour samples compared in normal samples in all gliomas (Fig. 3a) and high-grade gliomas (Additional file 4A). In low-grade gliomas, there was no difference between tumour and normal samples’ SUV and TBR of all intervals (Additional file 5A). The 60–90-min TBR diagnostic accuracy was the highest and significantly higher than all SUVs (AUCs in Table 2 and ROC curves in Fig. 3b, c). In high-grade gliomas, the diagnostic accuracy was highest in the 40–60 and 60–90 min in TBR, with a significantly higher accuracy of 40–60 min TBR than 20–40 min SUV (Additional file 4B). In low-grade gliomas, the 40–60 min TBR diagnostic accuracy was the highest and significantly higher than 40–60 min and 60–90 min SUV

Table 2 Comparison of diagnostic accuracy of [¹⁸F] FET SUV and TBR intervals in 7 patients with 66 samples

				SUV		TBR		
				20–40 min	40–60 min	60–90 min	20–40 min	40–60 min
	AUC			0.79	0.81	0.81	0.84	0.88
	95%CI			0.59–0.99	0.63–0.99	0.64–0.99	0.70–0.98	0.76–1.00
SUV	40–60 min	0.81	0.63–0.99	<i>p</i> = 0.377				
	60–90 min	0.81	0.64–0.99	<i>p</i> = 0.478	<i>p</i> = 0.747			
TBR	20–40 min	0.84	0.70–0.98	<i>p</i> = 0.166	<i>p</i> = 0.466	<i>p</i> = 0.595		
	40–60 min	0.88	0.76–1.00	<i>p</i> = 0.026	<i>p</i> = 0.026	<i>p</i> = 0.043	<i>p</i> = 0.158	
	60–90 min	0.90	0.79–1.00	<i>p</i> = 0.033	<i>p</i> = 0.043	<i>p</i> = 0.047	<i>p</i> = 0.082	<i>p</i> = 0.355

(Additional file 5B). The TBR of [¹⁸F] FET at 60–90 min was used for further analyses to compare with [¹¹C] choline, because of the higher diagnostic accuracy.

Comparison of [¹¹C] choline and [¹⁸F] FET PET

The diagnostic accuracy to detect tumour of the best quantitative map using [¹⁸F] FET is higher than the best quantitative map using [¹¹C] choline (AUC (95% CI): 0.87 (0.75–1.0) and 0.68 (0.51–0.85), *p* = 0.005), as plotted in Fig. 4. This was similar in high-grade gliomas, although not significant, while the diagnostic accuracy in low-grade gliomas was comparable between [¹⁸F] FET and [¹¹C] choline (Additional file 6). The TBR of [¹⁸F] FET PET at

60–90 min was strongly associated with tumour presence in multivariable models, but [¹¹C] choline was not (Table 3). In high-grade gliomas, both tracers were associated with tumour presence, while in low-grade gliomas none (Additional file 7).

Discussion

Our study demonstrates that [¹⁸F] FET PET is more accurate than [¹¹C] choline PET to detect glioma infiltration. Furthermore, our results suggest that the [¹⁸F] FET PET 60–90-min interval might have a higher diagnostic accuracy than the 20–40-min interval.

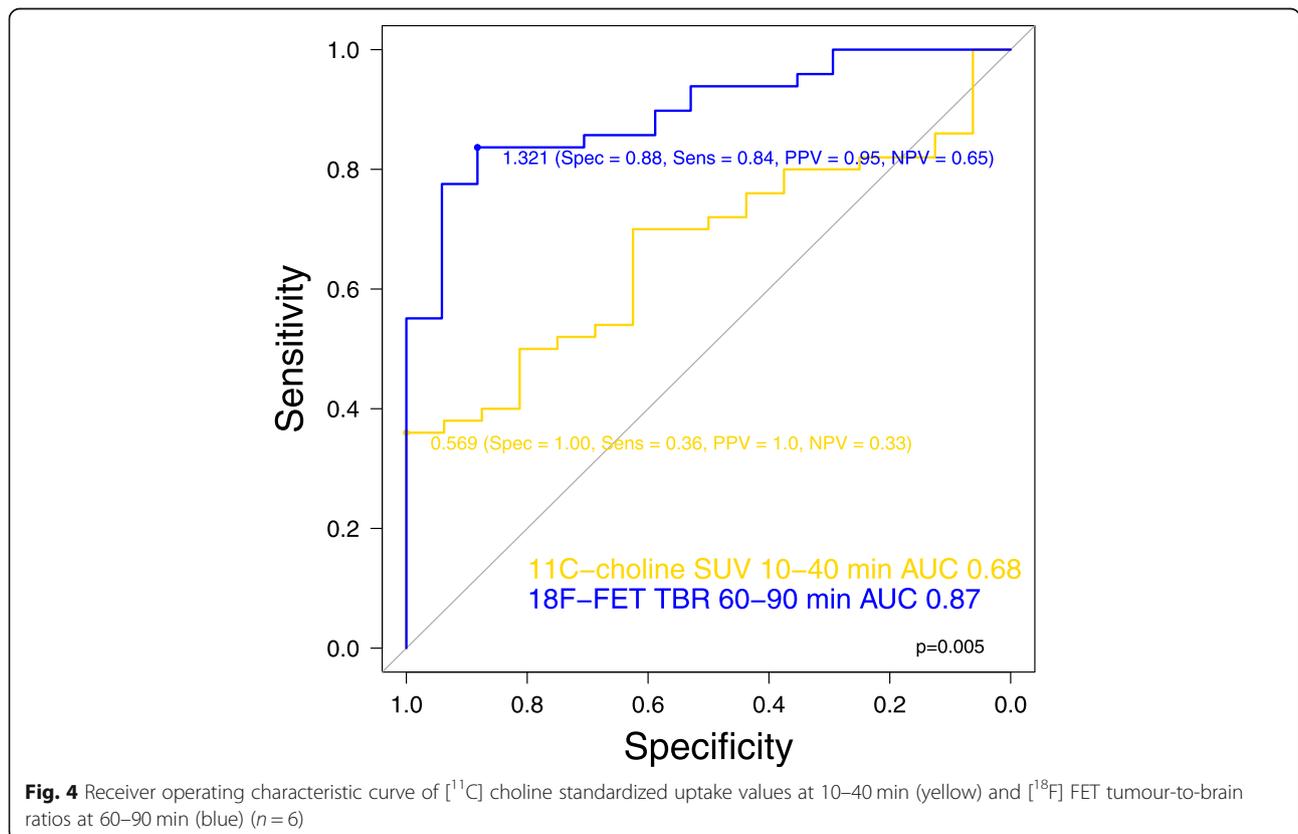

Fig. 4 Receiver operating characteristic curve of [¹¹C] choline standardized uptake values at 10–40 min (yellow) and [¹⁸F] FET tumour-to-brain ratios at 60–90 min (blue) (*n* = 6)

Table 3 Multivariable regression analysis with tumour-to-brain ratios of [¹¹C] choline and [¹⁸F] FET PET (*n* = 6)

	Coefficient	Standard Error	<i>P</i> value	AIC model
(Intercept)	-15.908	6.826	0.020	41.5
[¹¹ C] choline SUV 10–40 min	7.536	6.492	0.246	
[¹⁸ F] FET TBR 60–90 min	10.216	4.398	0.020	

Few studies have compared [¹⁸F] FET and [¹¹C] choline tracers in glioma [16, 18, 31]. These studies did not address glioma infiltration in patients, but differentiation of radiation necrosis and glioma recurrence in animals, [31] detection of metabolic hotspots for grading in low- and high-grade glioma [16] and the use of [¹¹C] choline PET in [¹⁸F] FET-negative low-grade gliomas [18]. In these studies, [¹⁸F] FET PET was better than [¹¹C] choline PET.

Our findings support the debate on the best interval for [¹⁸F] FET PET favouring the longer interval of 60–90 min over the recommended 20–40-min interval [32]. Others have found better detection of diffuse glioma at intervals over 60 min compared to shorter intervals as well [33]. On inspection of our PET maps, this can be explained by improved contrast between tumour and normal brain due to the mitigation of uptake in surrounding brain tissue. It remains to be determined whether the modest increase in accuracy of longer scan intervals is set off by the longer procedure time between tracer injection and scan completion.

Our findings of the accuracy of [¹⁸F] FET PET to discern tumour from normal confirm that of others. In a recent meta-analysis, pooling of seven [¹⁸F] FET PET studies resulted in an accuracy of 0.89 [6]. Combining MRI and FET PET was more accurate than MRI alone, [34] and [¹⁸F] FET PET accuracy was higher than intra-operative 5-ALA fluorescence [35]. The [¹⁸F] FET tracer seems to perform similar to the [¹¹C]-MET tracer [7]. Of interest, the patient with a WHO grade II oligodendroglioma had higher uptake of both [¹⁸F] FET and [¹¹C] choline than the WHO grade II astrocytomas. This may be attributable to the higher proliferation and microvessel counts in oligodendrogliomas [16, 36, 37]. *The lower accuracy in low-grade compared to high-grade gliomas has been described before* [38].

The profound difference in [¹⁸F] FET and [¹¹C] choline uptake in glioma may have several explanations. First, the cellular transport mechanism differs between these tracers. Uptake of [¹⁸F] FET is mediated by system L amino acid transporters (LAT) and uptake of [¹¹C] choline correlates with choline transporter-like 1 (CTL-1) expression [39, 40]. Second, choline metabolism is very fast, with the parent fraction of the tracer decreasing in

15 min to 27%, [41] compared to 87% in 120 min for [¹⁸F] FET [42], resulting in a better tracer availability of [¹⁸F] FET. Finally, the dependency of [¹⁸F] FET uptake on breakdown of the BBB was less than that of [¹¹C] choline, with high [¹⁸F] FET uptake also in tumour regions outside the area of contrast enhancement (Additional file 8). This is in line with preclinical studies and one human study comparing amino acid and choline tracers for the differentiation of glioma recurrence and radiation necrosis [21, 31, 43]. Other preclinical studies, however, found similar and even higher BBB dependency of [¹⁸F] FET compared with choline tracers [19, 22]. A potential explanation is the use of an acute radiation injury model in these studies, which has a more profound inflammatory response and more BBB disruption than seen in radiation necrosis.

A practical implication from our study is that glioma resections and radiation oncology plans may consider use of [¹⁸F] FET PET at late intervals to include glioma infiltration in local treatment plans. Amino acid tracers have been recommended to guide glioma resections [8].

Our study has some limitations. The number of patients for our detailed imaging protocol, which can be demanding for patients, is necessarily limited, although the number of samples is relatively large. The assessment of tumour presence by neuropathologists as a reference test is known to be subject to interobserver variation [44], which is partly accounted for by consensus assessment.

Conclusion

The [¹⁸F] FET tracer is more accurate than [¹¹C] choline to detect glioma infiltration. The most accurate [¹⁸F] FET maps are based on static TBR for the interval 60–90-min post-injection.

Additional files

Additional file 1: Standards for Reporting of Diagnostic Accuracy Studies statement checklist. (DOCX 40 kb)

Additional file 2: Comparison of [¹¹C] choline SUV and TBR in high-grade gliomas. (PDF 94 kb)

Additional file 3: Comparison of [¹¹C] choline SUV and TBR in low-grade gliomas. (PDF 96 kb)

Additional file 4: Comparison of [¹⁸F] FET SUV and TBR in high-grade gliomas. (PDF 111 kb)

Additional file 5: Comparison of [¹⁸F] FET SUV and TBR in low-grade gliomas. (PDF 108 kb)

Additional file 6: ROC curve of [¹¹C] choline and [¹⁸F] FET in high- and low-grade gliomas. (PDF 66 kb)

Additional file 7: Multivariable regression analysis with tumour-to-brain ratios of 11C-choline and 18F-FET PET for high- and low-grade gliomas. (XLSX 38 kb)

Additional file 8: Boxplot of [¹¹C] choline and [¹⁸F] FET SUV in samples with and without contrast enhancement in enhancing gliomas. (PDF 5 kb)

Abbreviations

[¹⁸F] FET: O-(2-[¹⁸F]-fluoroethyl)-L-tyrosine; 95% CI: 95% confidence intervals; AUC: Area under the ROC curve; BBB: Blood-brain barrier; FLAIR: Fluid-attenuated inversion recovery; HE: Haematoxylin and eosin; PET: Positron emission tomography; RANO: Response Assessment in Neuro-Oncology; ROC: Receiver operating characteristic; ROI: Region of interest; SUV: Standardized uptake value; T1G: T1-weighted gadolinium-enhanced; TBR: Tumour-to-brain ratio

Acknowledgements

None

Funding

A residency fellow grant from the Dutch Cancer Society (nr OAA/H1/VU 2015–7502 to N.V.), an institutional grant from the Cancer Centre Amsterdam (nr 2012-2-05 to P.C.W.H.), and a Netherlands Organization for Health Research and Development grant (10–10400–98-14002 to T.K), and F.B. is supported by the National Institute for Health Research University College London Hospitals biomedical research centre.

Availability of data and materials

The datasets used and/or analysed during the current study are available from the corresponding author on reasonable request.

Authors' contributions

NV, OSH, FB, PJP, JJH, JCR, WPV, PW, RB and PCWH were involved in the design of the study. NV, TK, MY, LAS, AJMR and PW acquired the data. NV, TK, AAL, RB and PCWH analysed and interpreted the data. All authors read and approved the final manuscript and agreed both to be personally accountable for the author's own contributions and to ensure that questions related to the accuracy or integrity of any part of the work, even ones in which the author was not personally involved, are appropriately investigated, resolved, and the resolution documented in the literature.

Ethics approval and consent to participate

The study protocol was approved by the Medical Ethics Committee of the Amsterdam UMC, VU University Medical Centre, and registered in the Dutch National Trial Register (<https://www.trialregister.nl/trial/5205>, unique identifier NTR5354). Informed consent was obtained from all individual participants included in the study. All procedures performed in studies involving human participants were in accordance with the ethical standards of the institutional and/or national research committee and with the 1964 Helsinki Declaration and its later amendments or comparable ethical standards.

Consent for publication

Not applicable.

Competing interests

The authors declare that they have no competing interests.

Publisher's Note

Springer Nature remains neutral with regard to jurisdictional claims in published maps and institutional affiliations.

Author details

¹Neurosurgical Center Amsterdam, Brain Tumour Center Amsterdam, Amsterdam UMC, location VUmc, De Boelelaan 1117, 1081 HV Amsterdam, The Netherlands. ²Department of Radiology & Nuclear Medicine, Amsterdam UMC, location VUmc, De Boelelaan 1117, 1081 HV Amsterdam, The Netherlands. ³Department of Anaesthesiology, Amsterdam UMC, location VUmc, De Boelelaan 1117, 1081 HV Amsterdam, The Netherlands. ⁴UCL institutes of Neurology & Healthcare Engineering, Gower St, Bloomsbury, London WC1E 6BT, UK. ⁵Department of Neurology, Brain Tumour Center Amsterdam, Amsterdam UMC, location VUmc, De Boelelaan 1117, 1081 HV Amsterdam, The Netherlands. ⁶Department of Pathology, Brain Tumour Center Amsterdam, Amsterdam UMC, location VUmc, De Boelelaan 1117, 1081 HV Amsterdam, The Netherlands. ⁷Princess Máxima Center for Paediatric Oncology, and Department of Pathology, University Medical Center Utrecht, Heidelberglaan 100, 3584 CX Utrecht, The Netherlands.

Received: 13 March 2019 Accepted: 28 May 2019

Published online: 28 June 2019

References

1. Jenkinson MD, Barone DG, Bryant A, Vale L, Bulbeck H, Lawrie TA, et al. Intraoperative imaging technology to maximise extent of resection for glioma. The Cochrane database of systematic reviews. 2018;1:CD012788. <https://doi.org/10.1002/14651858.CD012788.pub2>.
2. Ellingson BM, Bendszus M, Boxerman J, Barboriak D, Erickson BJ, Smits M, et al. Consensus recommendations for a standardized brain tumor imaging protocol in clinical trials. *Neuro-oncology*. 2015;17:1188–98. <https://doi.org/10.1093/neuonc/nov095>.
3. Kelly PJ, Dumas-Duport C, Scheithauer BW, Kall BA, Kispert DB. Stereotactic histologic correlations of computed tomography- and magnetic resonance imaging-defined abnormalities in patients with glial neoplasms. *Mayo Clin Proc*. 1987;62:450–9.
4. Pallud J, Varlet P, Devaux B, Geha S, Badoual M, Deroulers C, et al. Diffuse low-grade oligodendrogliomas extend beyond MRI-defined abnormalities. *Neurology*. 2010;74:1724–31. <https://doi.org/10.1212/WNL.0b013e3181e04264>.
5. Döbelbower MC, Burnett III OL, Nordal RA, Nabors LB, Markert JM, Hyatt MD, et al. Patterns of failure for glioblastoma multiforme following concurrent radiation and temozolomide. *Journal of medical imaging and radiation oncology*. 2011;55:77–81. <https://doi.org/10.1111/j.1754-9485.2010.02232.x>.
6. McDonald MW, Shu HK, Curran WJ Jr, Crocker IR. Pattern of failure after limited margin radiotherapy and temozolomide for glioblastoma. *Int J Radiat Oncol Biol Phys*. 2011;79:130–6. <https://doi.org/10.1016/j.ijrobp.2009.10.048>.
7. Verburg N, Hoefnagels FWA, Barkhof F, Boellaard R, Goldman S, Guo J, et al. Diagnostic accuracy of neuroimaging to delineate diffuse gliomas within the brain: a meta-analysis. *AJNR Am J Neuroradiol*. 2017;38:1884–91. <https://doi.org/10.3174/ajnr.A5368>.
8. Albert NL, Weller M, Suchorska B, Galldiks N, Soffietti R, Kim MM, et al. Response assessment in neuro-oncology working group and European Association for Neuro-Oncology recommendations for the clinical use of PET imaging in gliomas. *Neuro-oncology*. 2016;18:1199–208. <https://doi.org/10.1093/neuonc/now058>.
9. Goldman S, Levivier M, Pirotte B, Brucher JM, Wikler D, Damhaut P, et al. Regional methionine and glucose uptake in high-grade gliomas: a comparative study on PET-guided stereotactic biopsy. *Journal of nuclear medicine : official publication, Society of Nuclear Medicine*. 1997;38:1459–62.
10. Pirotte B, Goldman S, Massager N, David P, Wikler D, Vandesteene A, et al. Comparison of 18F-FDG and 11C-methionine for PET-guided stereotactic brain biopsy of gliomas. *Journal of nuclear medicine : official publication, Society of Nuclear Medicine*. 2004;45:1293–8.
11. Pafundi DH, Laack NN, Youland RS, Parney IF, Lowe VJ, Giannini C, et al. Biopsy validation of 18F-DOPA PET and biodistribution in gliomas for neurosurgical planning and radiotherapy target delineation: results of a prospective pilot study. *Neuro-oncology*. 2013;15:1058–67. <https://doi.org/10.1093/neuonc/not002>.
12. Murphy RC, Kawashima A, Peller PJ. The utility of 11C-choline PET/CT for imaging prostate cancer: a pictorial guide. *AJR Am J Roentgenol*. 2011;196:1390–8. <https://doi.org/10.2214/AJR.10.5491>.
13. Chalaye J, Costentin CE, Luciani A, Nault JC. Reply to: "response to: positron emission tomography/computed tomography with (18) F-fluorocholine improve tumor staging and treatment allocation in patients with hepatocellular carcinoma". *J Hepatol*. 2018;69:555–6. <https://doi.org/10.1016/j.jhep.2018.04.020>.
14. Quak E, Blanchard D, Houdu B, Le Roux Y, Ciappuccini R, Lireux B, et al. F18-choline PET/CT guided surgery in primary hyperparathyroidism when ultrasound and MIBI SPECT/CT are negative or inconclusive: the APACH1 study. *Eur J Nucl Med Mol Imaging*. 2018;45:658–66. <https://doi.org/10.1007/s00259-017-3911-1>.
15. Hara T, Kondo T, Hara T, Kosaka N. Use of 18F-choline and 11C-choline as contrast agents in positron emission tomography imaging-guided stereotactic biopsy sampling of gliomas. *J Neurosurg*. 2003;99:474–9. <https://doi.org/10.3171/jns.2003.99.3.0474>.
16. Kato T, Shinoda J, Nakayama N, Miwa K, Okumura A, Yano H, et al. Metabolic assessment of gliomas using 11C-methionine, [18F] fluorodeoxyglucose, and 11C-choline positron-emission tomography. *AJNR Am J Neuroradiol*. 2008;29:1176–82. <https://doi.org/10.3174/ajnr.A1008>.
17. Mertens K, Ham H, Deblaere K, Kalala JP, Van den Broecke C, Slaets D, et al. Distribution patterns of 18F-labelled fluoromethylcholine in normal

- structures and tumors of the head: a PET/MRI evaluation. *Clin Nucl Med*. 2012;37:e196–203. <https://doi.org/10.1097/RLU.0b013e31824c5dd0>.
18. Roelcke U, Bruehlmeier M, Hefti M, Hundsberger T, Nitzsche EU. F-18 choline PET does not detect increased metabolism in F-18 fluoroethyltyrosine-negative low-grade gliomas. *Clin Nucl Med*. 2012;37:e1–3. <https://doi.org/10.1097/RLU.0b013e3182336100>.
 19. Spaeth N, Wyss MT, Pahnke J, Biollaz G, Lutz A, Goepfert K, et al. Uptake of 18F-fluorocholine, 18F-fluoro-ethyl-L-tyrosine and 18F-fluoro-2-deoxyglucose in F98 gliomas in the rat. *Eur J Nucl Med Mol Imaging*. 2006;33:673–82. <https://doi.org/10.1007/s00259-005-0045-7>.
 20. Kwee SA, Coel MN, Lim J, Ko JP. Combined use of F-18 fluorocholine positron emission tomography and magnetic resonance spectroscopy for brain tumor evaluation. *Journal of neuroimaging: official journal of the American Society of Neuroimaging*. 2004;14:285–9. <https://doi.org/10.1177/1051228404264957>.
 21. Takenaka S, Asano Y, Shinoda J, Nomura Y, Yonezawa S, Miwa K, et al. Comparison of (11) C-methionine, (11) C-choline, and (18) F-fluorodeoxyglucose-PET for distinguishing glioma recurrence from radiation necrosis. *Neurol Med Chir*. 2014;54:280–9.
 22. Spaeth N, Wyss MT, Weber B, Scheidegger S, Lutz A, Verwey J, et al. Uptake of 18F-fluorocholine, 18F-fluoroethyl-L-tyrosine, and 18F-FDG in acute cerebral radiation injury in the rat: implications for separation of radiation necrosis from tumor recurrence. *Journal of nuclear medicine : official publication, Society of Nuclear Medicine*. 2004;45:1931–8.
 23. Verburg N, Pouwels PJ, Boellaard R, Barkhof F, Hoekstra OS, Reijneveld JC, et al. Accurate delineation of glioma infiltration by advanced PET/MR neuroimaging (FRONTIER study): a diagnostic study protocol. *Neurosurgery*. 2016;79:535–40. <https://doi.org/10.1227/NEU.0000000000001355>.
 24. Koopman T, Verburg N, Schuit RC, Pouwels PJW, Wesseling P, Windhorst AD, et al. Quantification of O-(2-[(18) F]fluoroethyl)-L-tyrosine kinetics in glioma. *EJNMMI Res*. 2018;8:72. <https://doi.org/10.1186/s13550-018-0418-0>.
 25. Verwer EE, Lammertsma AA, Boellaard R. Reply: simplified methods for quantification of 18F-fluoromethylcholine uptake: is SUVAUC, PP actually an SUV? *Journal of nuclear medicine : official publication, Society of Nuclear Medicine*. 2015;56:1806–7. <https://doi.org/10.2967/jnumed.115.164087>.
 26. Verburg N, Baayen JC, Idema S, Klitsie MA, Claus S, de Jonge CS, et al. In vivo accuracy of a frameless stereotactic drilling technique for diagnostic biopsies and Stereoelectroencephalography depth electrodes. *World neurosurgery*. 2016;87:392–8. <https://doi.org/10.1016/j.wneu.2015.11.041>.
 27. Louis DN, Perry A, Reifenberger G, von Deimling A, Figarella-Branger D, Cavenee WK, et al. The 2016 World Health Organization classification of tumors of the central nervous system: a summary. *Acta Neuropathol*. 2016;131:803–20. <https://doi.org/10.1007/s00401-016-1545-1>.
 28. Obuchowski NA. Nonparametric analysis of clustered ROC curve data. *Biometrics*. 1997;53:567–78.
 29. Akaike H. Information theory and an extension of the maximum likelihood principle. *Selected papers of Hirotugu Akaike*. Berlin: Springer; 1998. p. 199–213.
 30. Bossuyt PM, Reitsma JB, Bruns DE, Gatsonis CA, Glasziou PP, Irwig L, et al. STARD 2015: an updated list of essential items for reporting diagnostic accuracy studies. *Bmj*. 2015;351:h5527. <https://doi.org/10.1136/bmj.h5527>.
 31. Bolcaen J, Descamps B, Deblaere K, Boterberg T, De Vos Pharm F, Kalala JP, et al. (18) F-fluoromethylcholine (FCho), (18) F-fluoroethyltyrosine (FET), and (18) F-fluorodeoxyglucose (FDG) for the discrimination between high-grade glioma and radiation necrosis in rats: a PET study. *Nucl Med Biol*. 2015;42:38–45. <https://doi.org/10.1016/j.nucmedbio.2014.07.006>.
 32. Vander Borgh T, Asenbaum S, Bartenstein P, Halldin C, Kapucu O, Van Laere K, et al. EANM procedure guidelines for brain tumour imaging using labelled amino acid analogues. *Eur J Nucl Med Mol Imaging*. 2006;33:1374–80. <https://doi.org/10.1007/s00259-006-0206-3>.
 33. Lohmann P, Herzog H, Rota Kops E, Stoffels G, Judov N, Filss C, et al. Dual-time-point O-(2-[(18) F]fluoroethyl)-L-tyrosine PET for grading of cerebral gliomas. *Eur Radiol*. 2015;25:3017–24. <https://doi.org/10.1007/s00330-015-3691-6>.
 34. Pauleit D, Floeth F, Hamacher K, Riemenschneider MJ, Reifenberger G, Muller HW, et al. O-(2-[(18) F]fluoroethyl)-L-tyrosine PET combined with MRI improves the diagnostic assessment of cerebral gliomas. *Brain J Neurol*. 2005;128:678–87. <https://doi.org/10.1093/brain/awh399>.
 35. Floeth FW, Sabel M, Ewelt C, Stummer W, Felsberg J, Reifenberger G, et al. Comparison of (18) F-FET PET and 5-ALA fluorescence in cerebral gliomas. *Eur J Nucl Med Mol Imaging*. 2011;38:731–41. <https://doi.org/10.1007/s00259-010-1690-z>.
 36. Popperl G, Kreth FW, Mehrkens JH, Herms J, Seelos K, Koch W, et al. FET PET for the evaluation of untreated gliomas: correlation of FET uptake and uptake kinetics with tumour grading. *Eur J Nucl Med Mol Imaging*. 2007;34:1933–42. <https://doi.org/10.1007/s00259-007-0534-y>.
 37. Kracht LW, Friese M, Herholz K, Schroeder R, Bauer B, Jacobs A, et al. Methyl-[11C]-l-methionine uptake as measured by positron emission tomography correlates to microvessel density in patients with glioma. *Eur J Nucl Med Mol Imaging*. 2003;30:868–73. <https://doi.org/10.1007/s00259-003-1148-7>.
 38. Kratochwil C, Combs SE, Leotta K, Afshar-Oromieh A, Rieken S, Debus J, et al. Intra-individual comparison of (1)(8) F-FET and (1, 8) F-DOPA in PET imaging of recurrent brain tumors. *Neuro-oncology*. 2014;16:434–40. <https://doi.org/10.1093/neuonc/not199>.
 39. Brindle KM, Izquierdo-Garcia JL, Lewis DY, Mair RJ, Wright AJ. Brain tumor imaging journal of clinical oncology : official journal of the American Society of Clinical Oncology 2017;35:2432–8. doi:<https://doi.org/10.1200/JCO.2017.72.7636>.
 40. Glunde K, Bhujwala ZM, Ronen SM. Choline metabolism in malignant transformation. *Nat Rev Cancer*. 2011;11:835–48. <https://doi.org/10.1038/nrc3162>.
 41. Roivainen A, Forsback S, Gronroos T, Lehtikainen P, Kahkonen M, Sutinen E, et al. Blood metabolism of [methyl-11C]choline; implications for in vivo imaging with positron emission tomography. *Eur J Nucl Med*. 2000;27:25–32.
 42. Pauleit D, Floeth F, Herzog H, Hamacher K, Tellmann L, Muller HW, et al. Whole-body distribution and dosimetry of O-(2-[(18) F]fluoroethyl)-L-tyrosine. *Eur J Nucl Med Mol Imaging*. 2003;30:519–24. <https://doi.org/10.1007/s00259-003-1118-0>.
 43. Bolcaen J, Lybaert K, Moerman L, Descamps B, Deblaere K, Boterberg T, et al. Kinetic modeling and graphical analysis of 18F-fluoromethylcholine (FCho), 18F-fluoroethyltyrosine (FET) and 18F-fluorodeoxyglucose (FDG) PET for the discrimination between high-grade glioma and radiation necrosis in rats. *PLoS One*. 2016;11:e0161845. <https://doi.org/10.1371/journal.pone.0161845>.
 44. van den Bent MJ. Interobserver variation of the histopathological diagnosis in clinical trials on glioma: a clinician's perspective. *Acta Neuropathol*. 2010;120:297–304. <https://doi.org/10.1007/s00401-010-0725-7>.

Submit your manuscript to a SpringerOpen journal and benefit from:

- Convenient online submission
- Rigorous peer review
- Open access: articles freely available online
- High visibility within the field
- Retaining the copyright to your article

Submit your next manuscript at ► [springeropen.com](https://www.springeropen.com)