

# Cellular characteristics of keratin 19-positive canine hepatocellular tumours explain its aggressive behaviour

Renee G van Sprundel,<sup>1</sup> Ted SGAM van den Ingh,<sup>2</sup> Baukje A Schotanus,<sup>1</sup> Monique E van Wolferen,<sup>1</sup> Louis C Penning,<sup>1</sup> Jan Rothuizen,<sup>1</sup> Bart Spee<sup>1</sup>

► Additional material is published online only. To view please visit the journal online (<http://dx.doi.org/10.1136/vetreco-2016-000212>).

**To cite:** van Sprundel RG, van den Ingh TSGAM, Schotanus BA, *et al*. Cellular characteristics of keratin 19-positive canine hepatocellular tumours explain its aggressive behaviour. *Veterinary Record Open* 2017;**4**:e000212. doi:10.1136/vetreco-2016-000212

Received 20 April 2017  
Revised 9 August 2017  
Accepted 14 August 2017

## ABSTRACT

The expression of the hepatic progenitor cell marker keratin 19 (K19) in canine hepatocellular carcinomas is linked with a poor prognosis. To better understand this aggressive behaviour, K19-positive hepatocellular carcinomas (n=5) and K19-negative hepatocellular adenomas (n=6) were immunohistochemically stained for proteins involved in malignant tumour development. The K19-positive carcinomas showed marked positivity for platelet-derived growth factor receptor alpha polypeptide (PDGFR $\alpha$ ), laminin, integrin beta-1/CD29, B-cell-specific Moloney murine leukaemia virus Integration site 1, glypican-3 (GPC-3) and prominin-1/CD133, in contrast with K19-negative hepatocellular adenomas. Conversely, neurofibromatosis type 2 was highly expressed in the hepatocellular adenomas in contrast with the hepatocellular carcinomas. This expression pattern is clearly in line with the observed aggressive behaviour. The presence of the malignancy markers PDGFR $\alpha$  and GPC-3 might make it possible to develop specific strategies to intervene in tumour growth and to devise novel serological tests and personalised treatment methods for canine hepatocellular carcinomas.

## INTRODUCTION

Many tumours have been shown to possess characteristics of non-neoplastic stem cells.<sup>1</sup> This phenomenon indicates that these tumours have similar features as can be found in stem cells including a marked capacity for proliferation and the capacity to differentiate to various cell types, resulting in a heterogeneous population of neoplastic cells within a tumour.<sup>2</sup>

Adult stem cells in the liver are called hepatic progenitor cells (HPCs) and are activated in the majority of liver diseases.<sup>3-7</sup> HPCs may also be a potential source for carcinogenesis.<sup>8,9</sup> One specific marker has been proven to identify neoplastic cells with HPC characteristics in primary hepatic tumours. This marker, keratin 19 (K19), can be used for the identification of neoplasms with HPC characteristics and has resulted in a novel

classification scheme for primary hepatic neoplasms in both man,<sup>10,11</sup> dog<sup>12</sup> and cats.<sup>13</sup> The presence of K19-positivity in human liver tumours has been linked with a poor prognosis.<sup>9,14</sup> A comparable finding was made in dogs with regards to prognostic significance of K19-positivity in primary hepatocellular tumours.<sup>15</sup> Although K19-positivity is clearly associated with a poor prognosis, a mechanistic explanation for this remains unclear.

To better understand the aggressiveness, the authors investigated cellular characteristics of K19-positive hepatocellular tumours compared with K19-negative canine hepatocellular tumours. In this immunohistochemical study, several malignancy and cell-type-specific markers are evaluated including platelet-derived growth factor receptor alpha polypeptide (PDGFR $\alpha$ ),<sup>16,17</sup> integrin beta-1 (Itg $\beta$ 1/CD29),<sup>18</sup> laminin,<sup>19</sup> polycomb ring finger oncogene (B-cell-specific Moloney murine leukaemia virus integration site 1; Bmi-1),<sup>20</sup> glypican-3 (GPC-3),<sup>21,22</sup> neurofibromatosis type 2 (merlin/NF2),<sup>23,24</sup> macrophage marker MAC387<sup>25</sup> and CD133.<sup>26</sup> All these markers play a distinct role in the progression of tumours regarding angiogenesis, invasion, proliferation and increased survival. These cellular characteristics may provide insight into the mechanisms of malignant transformation of the K19-positive hepatocellular tumours and may help to devise novel personalised treatment methods.

## MATERIALS AND METHODS

Eleven formalin-fixed paraffin-embedded samples of primary liver tumours were selected from a group of 106 canine primary liver tumours implemented in a previous characterisation study.<sup>12</sup> The selection of the 11 hepatocellular tumours was based on K19-staining and comprised 6 out of the

CrossMark

<sup>1</sup>Clinical Sciences of Companion Animals, Utrecht University, Utrecht, The Netherlands

<sup>2</sup>TCCI Consultancy BV, Utrecht, The Netherlands

**Correspondence to**  
Dr. Bart Spee; [B.Spee@uu.nl](mailto:B.Spee@uu.nl)



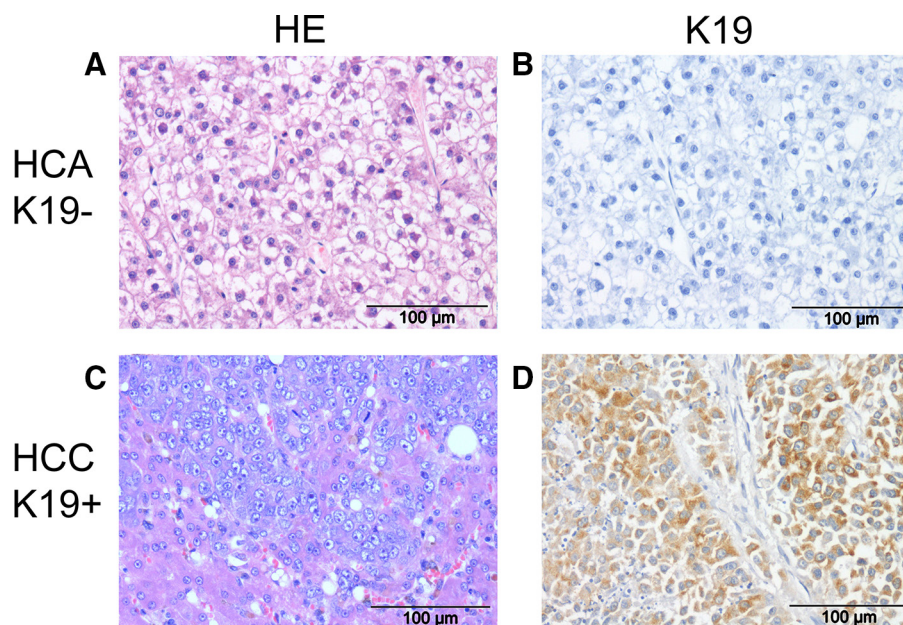

**Fig 1:** Representative histological characteristics of the selected canine tumours. HE staining of hepatocellular adenoma with well-demarcated tumour and differentiated hepatocytes (A). Keratin 19 (K19) staining of a hepatocellular adenoma (HCA) with negative staining in the neoplastic tissue (B). HE staining of hepatocellular carcinoma (HCC) with trabecular structures of hepatocytes and marked cellular/nuclear pleomorphism and mitotic figures. (C) K19 staining of a HCC with marked cytoplasmic staining of the tumour cells (D).

original 62 well-differentiated K19-negative hepatocellular adenomas (HCAs) and 5 out of the original 17 poorly differentiated K19-positive (>90 per cent of tumour cells positive) hepatocellular carcinomas (HCCs). Representative pictures of the histology and K19 staining are provided in [Fig 1](#).

Immunohistochemistry (IHC) was performed essentially as described previously<sup>12</sup> for PDGFR $\alpha$ , CD29, laminin, Bmi-1, GPC-3, NF2, MAC387 and CD133 ([Table 1](#)). Omission of the primary antibody as well as

isotype controls served as negative controls (data not shown).

## RESULTS

PDGFR $\alpha$ , a tyrosine kinase receptor, showed intense cytoplasmic positivity in 100 per cent of the tumour cells in all HCCs ([Fig 2A](#)) while in HCAs this staining was much less marked and was present in fewer cells ([Fig 2B](#)). Extracellular matrix component laminin presented a marked

**TABLE 1:** Antibody characteristics and experimental procedures for immunohistochemistry

Antibody	Manufacturer	Type	Clone	Antigen retrieval	Dilution	Wash buffer	Incubation
K19	Novocastra	Mouse mAb	b170	Proteinase K	1:100	TBS	O/N 4°C
PDGFR $\alpha$	Abcam	Rabbit Ab	Polyclonal	TE buffer	1:100	PBS	O/N 4°C
CD29	BD Biosciences	Mouse mAb	18/CD29	Citrate	1:100	PBS	O/N 4°C
Laminin	Abcam	Rabbit Ab	Polyclonal	Proteinase K	1:100	PBS	O/N 4°C
Bmi-1	Millipore	Mouse mAb	F6	TE buffer	1:150	PBS	O/N 4°C
Glypican-3	Biomosaics	Mouse mAb	1G12	Citrate	1:100	PBS	O/N 4°C
NF2	Sigma	Rabbit Ab	Polyclonal	Proteinase K	1:300	PBS	60 min. RT
MAC387	Abcam	Mouse mAb	MAC387	Proteinase K	1:1,000	PBS	O/N 4°C
CD133	eBioscience	Rat mAb	13A4	Pepsin	1:25	PBS	O/N 4°C
Isotype control	Vector laboratories	Mouse IgG	I-2000	TE buffer	Adjusted to concentration	PBS	O/N 4°C
Isotype control	Vector laboratories	Rabbit IgG	I-1000	TE buffer	Adjusted to concentration	PBS	O/N 4°C

Bmi-1, B-cell-specific Moloney murine leukaemia virus integration site 1; K19, keratin 19; mAb, monoclonal antibody; MAC387, macrophage antigen 387; NF2, neurofibromatosis type 2; O/N, overnight; PDGFR $\alpha$ , platelet-derived growth factor receptor alpha polypeptide; RT, room temperature; TBS, Tris-buffered saline; TE, Tris/EDTA buffer.



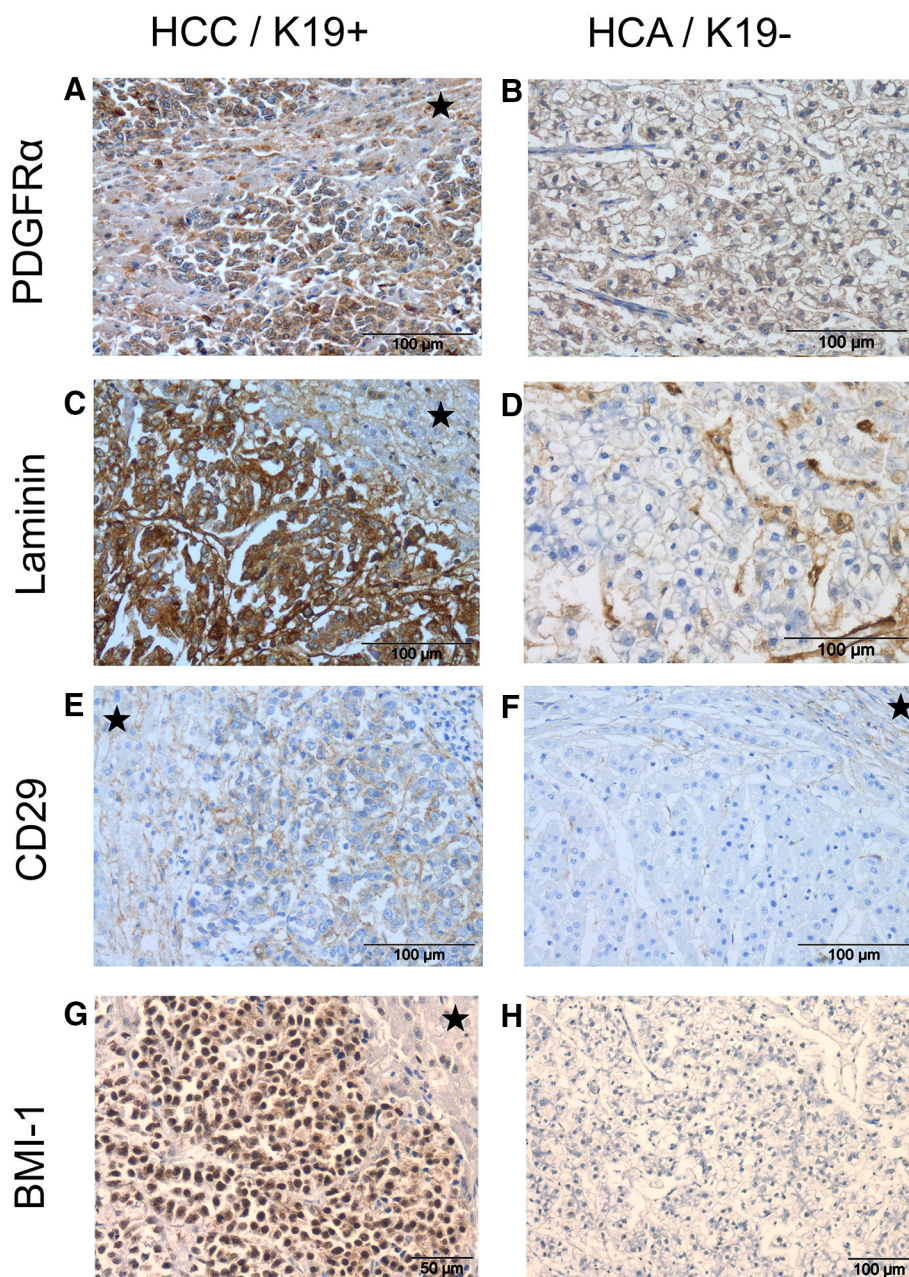

**Fig 2:** Immunohistochemical cellular characteristics. Hepatocellular carcinoma (HCC) with marked cytoplasmic positivity for platelet-derived growth factor receptor alpha polypeptide (PDGFR $\alpha$ ) of the tumour cells (A). Hepatocellular adenoma (HCA) with slight cytoplasmic positivity for PDGFR $\alpha$  of the tumour cells (B). HCC with marked cytoplasmic positivity for laminin of the tumour cells (C). HCC with neoplastic tissue negative and a marked cytoplasmic positivity for laminin in the sinusoidal lining (D). HCC with moderate cytoplasmic positivity for CD29 of the tumour cells (E). HCA with neoplastic tissue negative for CD29 (F). HCC with marked nuclear staining for B-cell-specific Moloney murine leukaemia virus integration site 1 (Bmi-1) with slight cytoplasmic positivity of the tumour cells (G). HCA with slight nuclear positivity for Bmi-1 of the tumour cells (H). K19, keratin 19.

cytoplasmic positivity in all HCCs (Fig 2C), in HCAs four out of six samples showed a slight to moderate cytoplasmic positivity, two adenomas remained negative (Fig 2D). Normal surrounding liver tissue showed marked positivity on cholangiocytes, smooth muscle tissue and portal vein endothelial cells (online supplementary figure 1). CD29, an integrin molecule that connects extracellular matrix (eg, laminin) with the cytoskeleton, exhibited a slight to moderate cytoplasmic positivity in four out

of five HCCs (Fig 2E), one carcinoma was negative for CD29. All HCAs were negative for CD29 (Fig 2F). Oncogenic and haematopoietic stem cell self-renewal factor Bmi-1 expressed moderate to marked nuclear staining with negative or slight cytoplasmic positivity in four out of five HCCs (Fig 2G), one HCC was negative. Two HCAs had local slight nuclear positivity and the other four were negative (Fig 2H). Normal surrounding liver tissue showed slight nuclear positivity in cholangiocytes (online



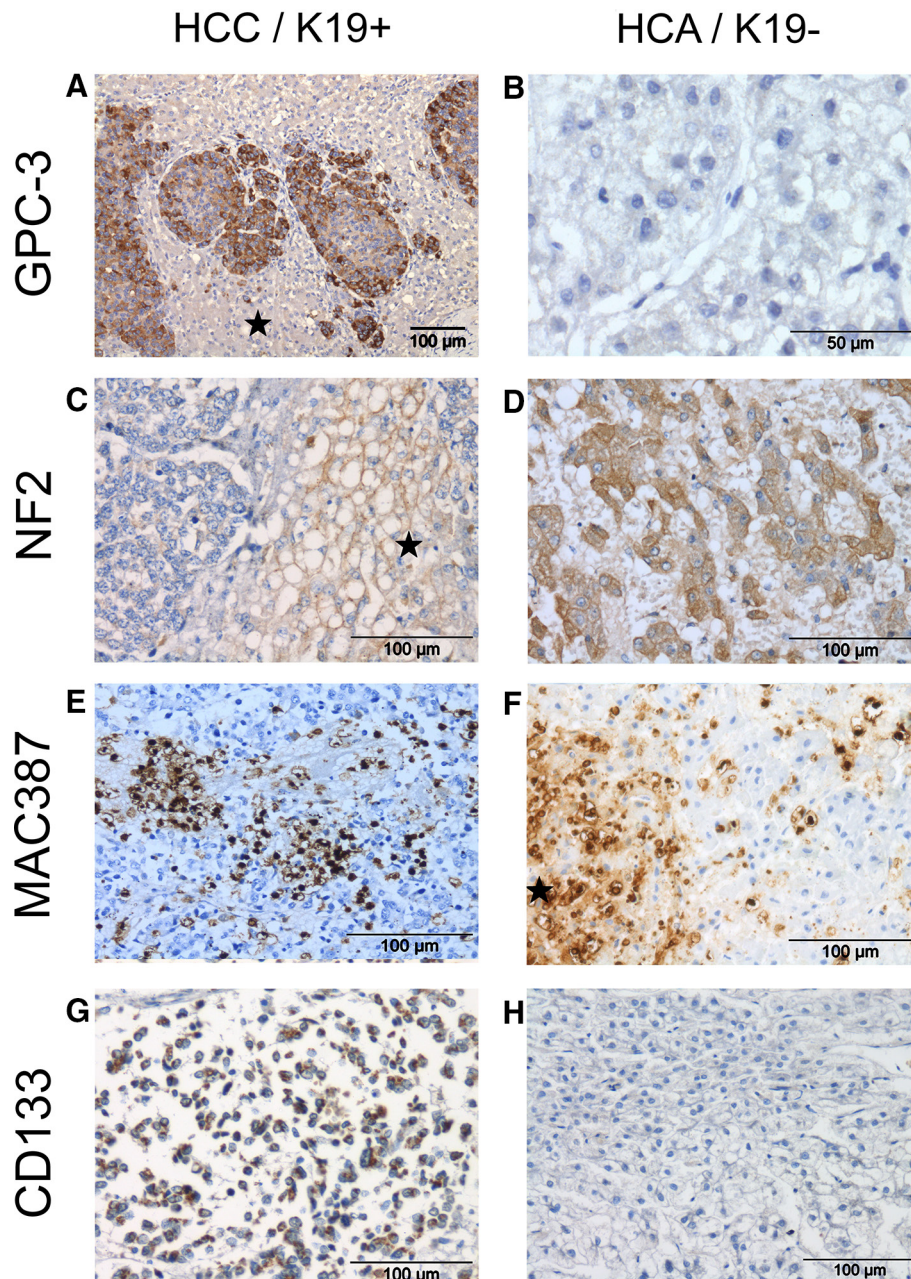

**Fig 3:** Immunohistochemical cellular characteristics. Hepatocellular carcinoma (HCC) with marked cytoplasmic positivity of tumour cells for glypican-3 (A). Hepatocellular adenoma (HCA) with neoplastic tissue negative for glypican-3 (B). HCC with neoplastic tissue (star) negative for neurofibromatosis type 2 (NF2), slight membranous positivity on the right side can be seen in the normal liver tissue (C). HCA with marked cytoplasmic and membranous positivity of the tumour cells NF2 (D). HCC with conglomerate of positive staining of macrophage antigen 387 (MAC387)-positive macrophages in an area of necrosis (e). HCA with infiltrate of MAC387-positive macrophages in and near an area of necrosis indicated by an asterisk (F). HCC with slight cytoplasmic staining of CD133 in the tumour cells (G). HCA with neoplastic tissue negative for CD133 (H).

supplementary figure 1). Malignancy marker GPC-3 showed a marked cytoplasmic positivity in 100 per cent of the tumour cells in all five HCCs (Fig 3A). The HCAs were all negative for GPC-3 (Fig 3B). NF2, a known tumour suppressor gene, expressed a slight cytoplasmic staining in three out of five HCCs, two carcinomas were negative (Fig 3C). All HCAs exhibited a moderate to marked cytoplasmic and/or membranous positivity for NF2 (Fig 3D). The adjacent normal liver tissue showed a slight membranous and cytoplasmic positivity of the hepatocytes and

a membranous positivity of the bile ducts. MAC387 is a macrophage marker and expressed moderate positivity in all hepatocellular tumours, macrophages were regularly observed in increased numbers near necrotic areas. There was no difference between the HCCs (Fig 3E) and HCAs (Fig 3F). In the adjacent normal liver tissue surrounding the tumours, a moderate number of macrophages could be found in both tumour types (online supplementary figure 1). For CD133, a classical somatic stem cell marker, a slight cytoplasmic staining in

**TABLE 2:** Immunohistochemical results on the canine hepatocellular tumours

Antibody	HCC (n=5)	HCA (n=6)
PDGFR $\alpha$	+++ (cytoplasmic)	+ (cytoplasmic)
CD29	0 (n=1) + - ++ (cytoplasmic; n=4)	0
Laminin	+++ (cytoplasmic)	0 (n=2) + (cytoplasmic; n=4)
Bmi-1	0 (n=1) ++ (nuclear and slight cytoplasmic; n=4)	0 - + (nuclear)
Glypican-3	+++	0
NF2	0 (n=2) + (cytoplasmic; n=3)	++ (cytoplasmic and membranous)
MAC387	+ - ++	+ - ++
CD133	+ (cytoplasmic)	0

Intensity of immunohistochemical staining on the hepatocellular tumours; 0, no staining; +, slight staining; ++, moderate staining; +++, marked staining.

Bmi-1, B-cell-specific Moloney murine leukaemia virus integration site 1; CD133, prominin-1; HCA, hepatocellular adenoma; HCC, hepatocellular carcinoma; NF2, neurofibromatosis type 2; MAC387, macrophage antigen 387; PDGFR $\alpha$ , platelet-derived growth factor receptor alpha polypeptide.

K19-positive canine HCCs was observed (Fig 3G), whereas CD133 was negative in canine hepatocellular adenomas and normal liver tissue (Fig 3H and online supplementary figure 1). CD133 was also negative in other canine primary hepatic epithelial tumours (ie, cholangiocellular carcinomas and hepatic neuroendocrine carcinomas (data not shown)). The immunohistochemical results of the hepatocellular tumours are summarised in Table 2.

## DISCUSSION

The enhanced expression of angiogenesis, tumour proliferation and malignant transformation markers (PDGFR $\alpha$ , CD29, laminin, Bmi-1, GPC-3 and CD133) in the canine HCCs compared with HCAs corresponds with the more malignant character of K19-positive carcinomas.<sup>17 19 27 28</sup>

The decreased expression of tumour-suppressor NF2 in the HCCs is in accordance with the human literature and supports the hypothesis that NF2 suppression correlates with enhanced expression of HCC characteristics and subsequently to the development of metastatic HCCs.<sup>24</sup> Whether this decrease is caused by the expression of an NF2 splice variant<sup>29</sup> remains to be determined. The presence of CD133 in the K19-positive canine HCCs demonstrates the stem cell character of these tumours. CD133 expression was previously observed in a small percentage (15 per cent) of canine HCCs.<sup>30</sup> The discrepancy between that study and ours might be related with the selection of the K19-positive (>90 per cent positivity) tumours with proven metastatic potential in this material.

The group size in this study is small, which is usually a study limitation. The selection of only 5 out of 17

K19-positive HCCs from the original retrospective characterisation study on canine primary epithelial hepatic tumours<sup>12</sup> was due to insufficient paraffin material to acquire high-quality material for the various IHC stainings and potentially affects the power of this study. The advantage, however, to have this very precise selection based on K19 expression is that the two groups of tumours used in this study were clearly defined, and this resulted in a clear-cut difference between these two groups regarding the angiogenesis, tumour proliferation and malignant transformation markers. In addition, the unexpected negative staining of Bmi-1 and CD29 in some HCCs (see Table 2) was observed in the same samples, indicating a possible fixation or long-term storage effect and can be perceived as a possible false negative staining pattern.

The high expression of PDGFR $\alpha$  offers potential ways for new therapeutic options in the veterinary field with the use of specific PDGFR $\alpha$  antagonists either as small molecules or with receptor-specific blocking antibodies. Targeted therapy in the form of selective tyrosine kinase inhibitors has transformed the management of various human cancers and represents a therapeutic breakthrough.<sup>31</sup> Imatinib, a tyrosine kinase inhibitor specific for PDGF-Rs (including PDGFR $\alpha$ ), c-KIT and BCR-ABL, has revolutionised the therapy of specific malignancies including HCCs.<sup>32</sup>

In the dog, GPC-3 can be used as a malignancy marker in HCCs.<sup>15</sup> The HCC-specific GPC-3 expression indicates the need to confirm the usefulness of GPC-3 as a blood serum marker for the detection and possible treatment for canine HCC, as was shown previously for human HCCs.<sup>33–35</sup>

In summary, the present study indicates that the differential expression of malignancy markers explains the malignant phenotype of HCC versus HCA. In addition, the marked expression of PDGFR $\alpha$  and GPC-3 in HCC can be used to develop a specific diagnostic serum test and a (personalised) therapeutic approach to intervene in tumour growth.

**Contributors** RS did the analysis and wrote the manuscript. TI analysed the samples. BA participated in the design of the study and helped write the manuscript. ME helped generate the data. LP and JR helped write the manuscript. BS conceived of the study, helped in the analysis and helped write the manuscript.

**Competing interests** None declared.

**Provenance and peer review** Not commissioned; externally peer reviewed.

**Data sharing statement** There are no additional unpublished data.

**Open Access** This is an Open Access article distributed in accordance with the Creative Commons Attribution Non Commercial (CC BY-NC 4.0) license, which permits others to distribute, remix, adapt, build upon this work non-commercially, and license their derivative works on different terms, provided the original work is properly cited and the use is non-commercial. See: <http://creativecommons.org/licenses/by-nc/4.0/>

© British Veterinary Association (unless otherwise stated in the text of the article) 2017. All rights reserved. No commercial use is permitted unless otherwise expressly granted.

## REFERENCES

- 1 Meacham CE, Morrison SJ. Tumour heterogeneity and cancer cell plasticity. *Nature* 2013;501:328–37.
- 2 Clevers H. The cancer stem cell: premises, promises and challenges. *Nat Med* 2011;17:313–9.
- 3 Libbrecht L, Roskams T. Hepatic progenitor cells in human liver diseases. *Semin Cell Dev Biol* 2002;13:389–96.
- 4 Roskams TA, Libbrecht L, Desmet VJ. Progenitor cells in diseased human liver. *Semin Liver Dis* 2003;23:385–96.
- 5 Schotanus BA, van den Ingh TS, Penning LC, et al. Cross-species immunohistochemical investigation of the activation of the liver progenitor cell niche in different types of liver disease. *Liver Int* 2009;29:1241–52.
- 6 Turner R, Lozoya O, Wang Y, et al. Human hepatic stem cell and maturational liver lineage biology. *Hepatology* 2011;53:1035–45.
- 7 Boulter L, Govaere O, Bird TG, et al. Macrophage-derived Wnt opposes Notch signaling to specify hepatic progenitor cell fate in chronic liver disease. *Nat Med* 2012;18:572–9.
- 8 Roskams T. Liver stem cells and their implication in hepatocellular and cholangiocarcinoma. *Oncogene* 2006;25:3818–22.
- 9 Govaere O, Komuta M, Berkers J, et al. Keratin 19: a key role player in the invasion of human hepatocellular carcinomas. *Gut* 2014;63:674–85.
- 10 Komuta M, Spee B, Vander Borgh S, et al. Clinicopathological study on cholangiocellular carcinoma suggesting hepatic progenitor cell origin. *Hepatology* 2008;47:1544–56.
- 11 Komuta M, Govaere O, Vandecaveye V, et al. Histological diversity in cholangiocellular carcinoma reflects the different cholangiocyte phenotypes. *Hepatology* 2012;55:1876–88.
- 12 van Sprundel RG, van den Ingh TS, Guscetti F, et al. Classification of primary hepatic tumours in the dog. *Vet J* 2013;197:596–606.
- 13 van Sprundel RG, van den Ingh TS, Guscetti F, et al. Classification of primary hepatic tumours in the cat. *Vet J* 2014;202:255–66.
- 14 Mann CD, Neal CP, Garcea G, et al. Prognostic molecular markers in hepatocellular carcinoma: a systematic review. *Eur J Cancer* 2007;43:979–92.
- 15 van Sprundel RG, van den Ingh TS, Desmet VJ, et al. Keratin 19 marks poor differentiation and a more aggressive behaviour in canine and human hepatocellular tumours. *Comp Hepatol* 2010;9:4.
- 16 Oseini AM, Roberts LR. PDGFRalpha: a new therapeutic target in the treatment of hepatocellular carcinoma? *Expert Opin Ther Targets* 2009;13:443–54.
- 17 Patel SH, Kneuert PJ, Delgado M, et al. Clinically relevant biomarkers to select patients for targeted inhibitor therapy after resection of hepatocellular carcinoma. *Ann Surg Oncol* 2011;18:3384–90.
- 18 Zhao G, Cui J, Qin Q, et al. Mechanical stiffness of liver tissues in relation to integrin  $\beta$ 1 expression may influence the development of hepatic cirrhosis and hepatocellular carcinoma. *J Surg Oncol* 2010;102:482–9.
- 19 Ozaki I, Yamamoto K, Mizuta T, et al. Differential expression of laminin receptors in human hepatocellular carcinoma. *Gut* 1998;43:837–42.
- 20 Wu J, Hu D, Zhang R. Depletion of Bmi-1 enhances 5-fluorouracil-induced apoptosis and autophagy in hepatocellular carcinoma cells. *Oncol Lett* 2012;4:723–6.
- 21 Libbrecht L, Severi T, Cassiman D, et al. Glypican-3 expression distinguishes small hepatocellular carcinomas from cirrhosis, dysplastic nodules, and focal nodular hyperplasia-like nodules. *Am J Surg Pathol* 2006;30:1405–11.
- 22 Bioulac-Sage P, Rebouissou S, Thomas C, et al. Hepatocellular adenoma subtype classification using molecular markers and immunohistochemistry. *Hepatology* 2007;46:740–8.
- 23 Morrison H, Sherman LS, Legg J, et al. The NF2 tumor suppressor gene product, merlin, mediates contact inhibition of growth through interactions with CD44. *Genes Dev* 2001;15:968–80.
- 24 Benhamouche S, Curto M, Saotome I, et al. Nf2/merlin controls progenitor homeostasis and tumorigenesis in the liver. *Genes Dev* 2010;24:1718–30.
- 25 Subimerb C, Pinlaor S, Khuntikeo N, et al. Tissue invasive macrophage density is correlated with prognosis in cholangiocarcinoma. *Mol Med Rep* 2010;3:597–605.
- 26 Chan AW, Tong JH, Chan SL, et al. Expression of stemness markers (CD133 and EpCAM) in prognostication of hepatocellular carcinoma. *Histopathology* 2014;64:935–50.
- 27 Sung YK, Hwang SY, Park MK, et al. Glypican-3 is overexpressed in human hepatocellular carcinoma. *Cancer Sci* 2003;94:259–62.
- 28 Yin T, Wei H, Leng Z, et al. Bmi-1 promotes the chemoresistance, invasion and tumorigenesis of pancreatic cancer cells. *Chemotherapy* 2011;57:488–96.
- 29 Luo ZL, Cheng SQ, Shi J, et al. A splicing variant of merlin promotes metastasis in hepatocellular carcinoma. *Nat Commun* 2015;6:8457.
- 30 Cogliati B, Aloia TP, Bosch RV, et al. Identification of hepatic stem/progenitor cells in canine hepatocellular and cholangiocellular carcinoma. *Vet Comp Oncol* 2010;8:112–21.
- 31 Iqbal N. Imatinib: A Breakthrough of Targeted Therapy in Cancer. *Chemother Res Pract* 2014:1–9.
- 32 Lachenmayer A, Alsinet C, Chang CY, et al. Molecular approaches to treatment of hepatocellular carcinoma. *Dig Liver Dis* 2010;42(Suppl 3):S264–S272.
- 33 Capurro M, Wanless IR, Sherman M, et al. Glypican-3: a novel serum and histochemical marker for hepatocellular carcinoma. *Gastroenterology* 2003;125:89–97.
- 34 Filmus J, Capurro M. Glypican-3: a marker and a therapeutic target in hepatocellular carcinoma. *Febs J* 2013;280:2471–6.
- 35 Zhu AX, Gold PJ, El-Khoueiry AB, et al. First-in-man phase I study of GC33, a novel recombinant humanized antibody against glypican-3, in patients with advanced hepatocellular carcinoma. *Clin Cancer Res* 2013;19:920–8.



# Cellular characteristics of keratin 19-positive canine hepatocellular tumours explain its aggressive behaviour

Renee G van Sprundel, Ted SGAM van den Ingh, Baukje A Schotanus, Monique E van Wolferen, Louis C Penning, Jan Rothuizen and Bart Spee

*Vet Rec Open* 2017 4:

doi: 10.1136/vetreco-2016-000212

---

Updated information and services can be found at:

<http://vetrecordopen.bmj.com/content/4/1/e000212>

---

*These include:*

## References

This article cites 34 articles, 5 of which you can access for free at: <http://vetrecordopen.bmj.com/content/4/1/e000212#ref-list-1>

## Open Access

This is an Open Access article distributed in accordance with the Creative Commons Attribution Non Commercial (CC BY-NC 4.0) license, which permits others to distribute, remix, adapt, build upon this work non-commercially, and license their derivative works on different terms, provided the original work is properly cited and the use is non-commercial. See: <http://creativecommons.org/licenses/by-nc/4.0/>

## Email alerting service

Receive free email alerts when new articles cite this article. Sign up in the box at the top right corner of the online article.

---

## Topic Collections

Articles on similar topics can be found in the following collections

[Companion or pet animals](#) (17)  
[Open access](#) (85)

---

## Notes

---

To request permissions go to:

<http://group.bmj.com/group/rights-licensing/permissions>

To order reprints go to:

<http://journals.bmj.com/cgi/reprintform>

To subscribe to BMJ go to:

<http://group.bmj.com/subscribe/>