

# Focal MRI-Guided Salvage High-Dose-Rate Brachytherapy in Patients With Radiorecurrent Prostate Cancer

Technology in Cancer Research & Treatment  
2017, Vol. 16(6) 1194–1201  
© The Author(s) 2017  
Reprints and permission:  
sagepub.com/journalsPermissions.nav  
DOI: 10.1177/1533034617741797  
journals.sagepub.com/home/tct  


Metha Maenhout, MD<sup>1</sup>, Max Peters, MD, PhD, MSc<sup>1</sup>, Marco van Vulpen, MD, PhD<sup>2</sup>,  
Marinus A. Moerland, PhD<sup>1</sup>, Richard P. Meijer, MD, PhD<sup>1</sup>,  
Maurice A. A. J. van den Bosch, MD, PhD<sup>1</sup>, Paul L. Nguyen, MD<sup>3</sup>,  
Steven J. Frank, MD<sup>4</sup>, and Jochem R. N. van der Voort van Zyp, MD, PhD<sup>1</sup>

## Abstract

**Introduction:** Whole-gland salvage treatment of radiorecurrent prostate cancer has a high rate of severe toxicity. The standard of care in case of a biochemical recurrence is androgen deprivation treatment, which is associated with morbidity and negative effects on quality of life. A salvage treatment with acceptable toxicity might postpone the start of androgen deprivation treatment, might have a positive influence on the patients' quality of life, and might even be curative. Here, toxicity and biochemical outcome are described after magnetic resonance imaging–guided focal salvage high-dose-rate brachytherapy in patients with radiorecurrent prostate cancer.

**Materials and Methods:** Seventeen patients with pathologically proven locally recurrent prostate cancer were treated with focal high-dose-rate brachytherapy in a single 19-Gy fraction using magnetic resonance imaging for treatment guidance. Primary radiotherapy consisted of external beam radiotherapy or low-dose-rate brachytherapy. Tumors were delineated with Ga-68–prostate-specific membrane antigen or F18-choline positron emission tomography in combination with multiparametric magnetic resonance imaging. All patients had a prostate-specific antigen level of less than 10 ng/mL at the time of recurrence and a prostate-specific antigen doubling time of  $\geq 12$  months. Toxicity was measured by using the Common Terminology Criteria for Adverse Events version 4. **Results:** Eight of 17 patients had follow-up interval of at least 1 year. At a median follow-up interval of 10 months (range 3–40 months), 1 patient experienced a biochemical recurrence according to the Phoenix criteria, and prostate-specific membrane antigen testing revealed that this was due to a distant nodal metastasis. One patient had a grade 3 urethral stricture at 2 years after treatment. **Conclusion:** Focal salvage high-dose-rate brachytherapy in patients with radiorecurrent prostate cancer showed grade 3 toxicity in 1 of 17 patients and a distant nodal metastasis in another patient. Whether this treatment option leads to cure in a subset of patients or whether it can successfully postpone androgen deprivation treatment needs further investigation.

## Keywords

focal treatment, HDR brachytherapy, MRI guidance, recurrent prostate cancer, salvage treatment

## Abbreviations

ADT, androgen deprivation treatment; BT, brachytherapy; CT, computed tomography; CTV, clinical target volume; D10%, dose received by 10% of the specified volume; D95%, dose to 95% of the specified volume; DT, doubling time; EBRT, external beam radiotherapy; ED, erectile dysfunction; GI, gastrointestinal; GU, genitourinary; GTV, gross tumor volume; HDR, high-dose-rate;

<sup>1</sup> Department of Radiotherapy, University Medical Center Utrecht, Utrecht, the Netherlands

<sup>2</sup> Department of Urology, University Medical Center Utrecht, Utrecht, the Netherlands

<sup>3</sup> Department of Radiation Oncology, Dana Farber Cancer Institute, Boston, MA, USA

<sup>4</sup> Department of Radiation Oncology, The University of Texas MD Anderson Cancer Center, Houston, TX, USA

## Corresponding Author:

Metha Maenhout, MD, University Medical Center Utrecht, Heidelberglaan 100, Utrecht, 3584CX, the Netherlands.

Email: m.maenhout@umcutrecht.nl



Creative Commons Non Commercial CC BY-NC: This article is distributed under the terms of the Creative Commons Attribution-NonCommercial 4.0 License (<http://www.creativecommons.org/licenses/by-nc/4.0/>) which permits non-commercial use, reproduction and distribution of the work without further permission provided the original work is attributed as specified on the SAGE and Open Access pages (<https://us.sagepub.com/en-us/nam/open-access-at-sage>).

HIFU, high-intensity frequency ultrasound; IPSS, International Prostate Symptom Score; LDR, low-dose-rate; MRI, magnetic resonance imaging; mp, multiparametric; OAR, organ at risk; PET, positron emission tomography; PSA, prostate-specific antigen; PSMA, Ga-68-prostate-specific membrane antigen PET-CT; QoL, quality of life.

Received: February 10, 2017; Revised: May 17, 2017; Accepted: July 17, 2017.

## Introduction

The high incidence of radiorecurrent prostate cancer poses a significant problem in clinical practice.<sup>1,2</sup> Up to 50% of patients may experience a recurrence within 10 years after primary radiotherapy,<sup>1,3,4</sup> and some of these recurrence will be purely local. Zumsteg *et al* analyzed recurrences in 2694 patients and found true local recurrences to be the most common form of first recurrence.<sup>2</sup> Eight-year cumulative rates of local recurrence in the prostate were 3.5%, 9.8%, and 14.6% for patients with low-, intermediate-, and high-risk disease.<sup>2</sup>

For patients diagnosed with recurrent prostate cancer after primary radiotherapy, various whole-gland salvage options have been described, such as salvage radical prostatectomy, salvage brachytherapy (BT), salvage high-intensity frequency ultrasound (HIFU), and salvage cryosurgery. All of these treatment options have been described in retrospective studies. Some of these studies showed significant failure rates and rates of late toxicity of up to 30%.<sup>5-9</sup> Severe toxicity consisted of grade  $\geq 3$  urinary incontinence and obstruction and fistula formation between the rectum and urethra,<sup>9</sup> with rates of grade 3 erectile dysfunction (ED) of up to 90%.<sup>9</sup> Still, some recent series showed acceptable biochemical outcomes and toxicity rates using modern techniques for whole-gland salvage.<sup>10,11</sup> For example, Baumann *et al*<sup>11</sup> showed a 5-year relapse-free survival rate of 79% and only 15% late grade 3 genitourinary (GU) toxicity in whole-gland salvage with adjuvant short-term antiandrogen treatment. The goal of our focal salvage high-dose-rate BT (HDR-BT) is to postpone/prevent antiandrogen treatment, because this can negatively affect on the quality of life (QoL) for the patient.

In case of a biochemical recurrence, androgen deprivation treatment (ADT) is the most common treatment worldwide, with approximately 98% of patients being treated in this manner.<sup>12</sup> However, hormonal therapy is associated with significant side effects and has a major influence on QoL.<sup>13,14</sup>

Currently, new magnetic resonance imaging (MRI) and positron emission tomography (PET) have become available in clinical practice; these modalities have a high sensitivity and specificity to detect local recurrence in the prostate as well as early metastases. Available imaging techniques for clinical practice include multiparametric MRI (mp-MRI), F18 or C11-choline PET, and 68 Gallium (Ga)-prostate-specific membrane antigen (PSMA) PET-computed tomography (CT).<sup>15-24</sup>

Current studies indicate that radiorecurrences in prostate cancer occur mainly at the site of the index lesion,<sup>25-27</sup> suggesting that the delivered dose from the primary treatment may not have been sufficient to eradicate all tumor cells. Focal salvage HDR-BT with a high dose to the recurrent lesion may eliminate

all prostate cancer cells and prevent another local recurrence or potential future metastasis. The clinical benefit of focal HDR-BT could be cure or postponement of ADT and therefore preservation of QoL by preventing or postponing its severe toxicity.

Several studies regarding focal/hemigland salvage low-dose-rate (LDR) BT of the prostate have already shown this treatment modality to be feasible and safe.<sup>5,6,28,29</sup> Still, a further reduction in treatment volume may be expected when using mp-MRI because it is often possible to clearly identify the gross tumor volume (GTV) and therefore allow truly focal treatment, possibly with less gastrointestinal (GI) and GU toxicity. Magnetic resonance imaging guidance during the procedure allows it to be adapted to address changes in anatomy and provides an online check of the catheter position and real-time adaptation of the treatment plan if the anatomy changes significantly.

In this study, we describe biochemical outcomes and toxicity after a single 19-Gy fraction of focal salvage HDR-BT guided by a 1.5 T MRI scanner in an outpatient setting.

## Materials and Methods

### Patients

From July 2013 through June 2016, 17 patients were treated with MRI-guided focal salvage HDR-BT. All patients had a localized prostate cancer recurrence after prior radiotherapy.

Before salvage treatment, all patients underwent 18F-choline PET-CT or 68-Ga-PSMA PET-CT to exclude distant metastases. All recurrences were pathologically proven. Biopsies to detect recurrence were done with a focal transperineal MR-guided procedure. All patients had a recurrence at least 2 years after the primary treatment. At the time of salvage treatment, prostate-specific antigen (PSA) levels were all below 10 ng/mL, the PSA doubling time (DT) was above 12 months, and all patients had International Prostate Symptom Score (IPSS) of less than 15 before focal salvage HDR-BT. All recurrences were T2 as measured by MRI.

This study was approved by our local institutional review boards, and written informed consent was obtained from all patients.

### Treatment Procedures

Before treatment, all patients underwent diagnostic MRI with a 3.0 T MRI scanner. A T2-weighted, diffusion-weighted imaging sequence and a dynamic contrast-enhanced sequence were used to delineate the GTV and organs at risk (OARs). A

T1-weighted sequence was used to exclude bleeding artefacts, for example, caused by biopsies. Scanning with F18-choline PET-CT or 68-Ga-PSMA PET-CT was used to confirm GTV location and exclude metastatic disease. A margin of 5 mm was added around the GTV within the prostatic contour to obtain the clinical target volume (CTV). No margin was used around the CTV to form a planning target volume, because in HDR BT, the source and dose distribution move along with the tumor.

During treatment, the MR images were imported in Oncentra Prostate (Elekta, Veenendaal, the Netherlands) and intraoperatively rigidly registered with real-time-acquired transrectal ultrasonography images based on the prostate contour, and emphasis was put on a best possible match for the GTV. Catheters were inserted transperineally through a specially designed, manually deconstructable template. The number of catheters placed depended on the CTV volume and shape and its relation with the OARs. After catheter placement, the patient was transported to the 1.5 T MR scanner (Ingenia, Philips Medical Systems, Best, the Netherlands), and catheter reconstruction was done based on the newly acquired MR images. The intraoperative MRI consisted of series of transversal T2-weighted turbo spin echo images and 2 series of 3-dimensional balanced turbo gradient echo images, one with spectral attenuated inversion recovery and one with spectral presaturation with inversion recovery. No endorectal coils were used. All contours were transported from the pretreatment 3.0 T MRI scanner to the intraoperative 1.5 T MRI scanner through rigid registration, followed by manual adaptation of delineations, eg, due to intraoperative swelling. Contours were adjusted by the radiation oncologists to account for prostate swelling and movement of OARs. The urethra was identified by the urethral catheter. Afterward, the final treatment plan was generated based on the adapted MR delineations and catheter positions using dose-volume histogram-based inverse optimization. Then, the single fraction of 19 Gy was administered. Figure 1 shows the MRI/HDR treatment setup. Focal irradiation was delivered in a single fraction. The dose prescribed to the CTV was defined as 19 Gy to at least 95% of the volume (D95) of the GTV. Constraints for the rectum and bladder were defined in terms of D1 cc, that is, a dose to 1 cc of rectum or bladder of <12 Gy; the constraint for the urethra was a dose to 10% of the urethra (D10%) of <17.7 Gy. All treatments were done on an outpatient basis.

### Toxicity Assessment and PSA Measurements

Toxicity was assessed with the Common Terminology Criteria for Adverse Events version 4 and, with PSA monitoring, was reported at 4 weeks after treatment and subsequently every 3 months during the first year after treatment, every 6 months during the second year, and annually thereafter. Patients with biochemical failure according to the Phoenix definition (nadir PSA + 2 ng/mL) were reassessed for local recurrence and distant metastases. For patients with a biochemical failure according to the Phoenix definition, follow-up imaging was done with Ga-68-PSMA.

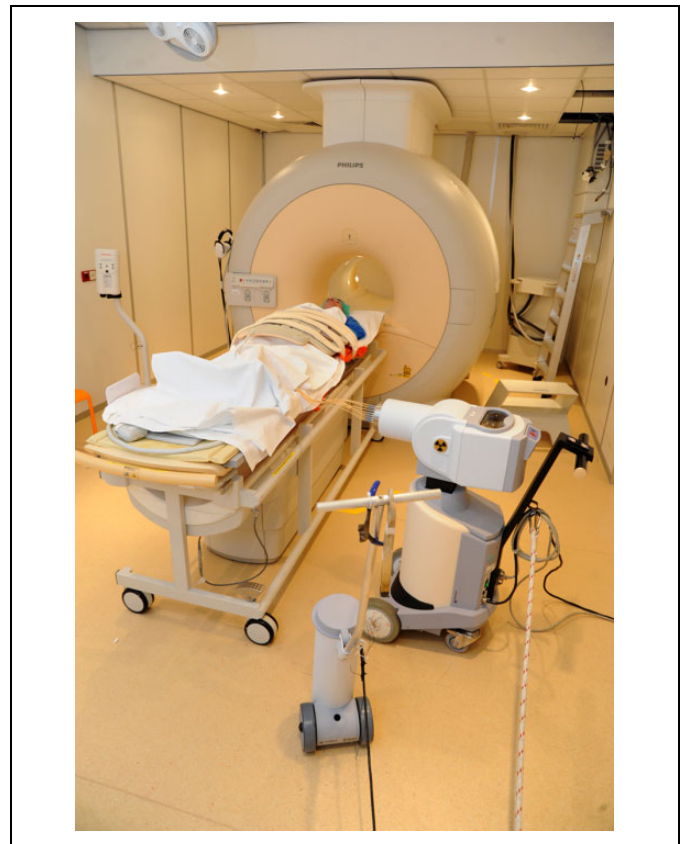

**Figure 1.** Depiction of the treatment area. The patient is lying on the magnetic resonance imaging table and has the catheters inserted in the clinical target volume in the prostate. The high-dose-rate (HDR) afterloader is connected to the different catheters for HDR delivery.

## Results

### Baseline Characteristics

Table 1 shows patient characteristics. Median follow-up time was 10 months (range 3-40 months). Eight of 17 patients had follow-up for at least 1 year. The age of the treated patients ranged from 58 to 78 years, with a median of 69 years. At the time of primary treatment, 4 patients had stage T3 disease and the other 13 patients did not have extracapsular extension at that time. One patient had a Gleason score of 8 before primary treatment, and all other patients had a Gleason score of 7 (4 + 3) or less. The PSA level at primary treatment was a median 13.2 ng/mL (range 3.3-28 ng/mL). For 9 patients, the primary treatment was LDR-BT with I-125 seeds, and the other 8 patients received external beam radiotherapy (EBRT). Median time to relapse was 8 years (range 2.5-19 years). Median PSA level before salvage was 4.8 ng/mL (range 0.89-6.8 ng/mL) and the PSA-DT was 17 months (range 12-40 months). The median IPSS was 7 (range 1-18). All patients had an IPSS score of <15 except for 1 patient with an IPSS score of 18. At intake, however, his urinary complaints did not match an IPSS score of 18, and so a formal exception was granted and this patient was included in the study.

**Table 1.** Patient Characteristics.<sup>a,b</sup>

Patient Number	Age (at Salvage), years	T-Status (at Time of Primary Treatment)	Gleason Score (at Primary Treatment)	PSA (at Primary Treatment), ng/mL	Primary Treatment, Dose, Number of Fractions	Time to Relapse, years	PSA at Salvage, ng/mL	PSA Doubling Time at Salvage, months	IPSS Before Salvage
1	74	T2-3	6	16.8	I-125, 145 Gy, 1	19	4.6	17.4	10
2	78	T3a	6	13.9	EBRT, 70 Gy, 35	3.5	4.8	12	5
3	69	T2/T3	6	9.5	EBRT, 72 Gy, 36	10	3.7	24.5	2
4	66	T1c	5	15.7	I-125, 144 Gy, 1	3	5.4	17	3
5	70	T3a	6	13	EBRT, 77 Gy, 35	2.5	6.8	12.1	8
6	64	T1c	6	7	I-125, 145 Gy, 1	8.5	6.3	17	7
7	72	T2	7	13.4	EBRT, 73.8 Gy, 33	8	5.4	18.4	6
8	69	T2	7	5.4	I-125, 145 Gy, 1	13	0.89	23.1	7
9	65	T2a	5	5.7	I-125, 145 Gy, 1	9	6	37	7
10	68	T3a	7	23.5	EBRT, 76 Gy, 35	11.5	6.6	40	5
11	69	T1c	6	16.9	I-125, 145 Gy, 1	6	3.5	26.7	1
12	66	T2	8	8.4	EBRT, NA	5	6.8	14.6	11
13	74	T2a	6	28	EBRT, 76 Gy, 35	8-9	4.6	17.2	7
14	66	T1c	7	9.5	EBRT, 77 Gy, 35	5	6.1	21.7	8
15	66	T1c	6	3.3	I-125, 145 Gy, 1	7	3.3	12.2	12
16	58	T1c	6	13	I-125, 145 Gy, 1	7	3.3	14.2	6
17	73	T1c	6	15	I-125, 145 Gy, 1	9.5	1.9	16.8	18

Abbreviations: EBRT, external beam radiotherapy; I-125, iodine 125 seed brachytherapy; IPSS, International Prostate Symptom Score; NA, not applicable; PSA, prostate-specific antigen.

<sup>a</sup>According to the D'Amico risk classification, 1 patient (patient 15) had low-risk disease, 9 had intermediate-risk disease (patients 4, 6, 7, 8, 9, 11, 14, 16, and 17), and 7 had high-risk disease (patients 1, 2, 3, 5, 10, 12, and 13).

<sup>b</sup>Gleason score is often difficult to determine in recurrent prostate cancer.

## Biochemical Outcomes

In total, 6 of 17 patients had a PSA rise of 0.2 ng/mL or more during follow-up, and 1 patient had a biochemical recurrence per the Phoenix criteria. That patient developed multiple distant metastases visualized on a 68-Ga-PSMA PET-CT scan. Prostate-specific antigen values dropped in all other patients. Prostate-specific antigen curves for all patients are depicted in Figure 2. Biochemical disease-free survival is depicted in Figure 3. The Kaplan-Meier biochemical disease-free survival estimate at 12 months was 92% (95% confidence interval 77%-100%).

## Toxicity

Toxicity scores over time are shown in Table 2.

Acute toxicity (defined as toxicity occurring within the 90 days after treatment) was limited. For urinary toxicity, only 2 patients developed grade 2, and no patient had grade 3. For rectal toxicity, none of the patients showed grade 2 or 3. Two patients developed grade 2 fatigue.

Late toxicity was defined as toxicity occurring more than 90 days after treatment. For urinary toxicity, 2 additional patients (4 in total) developed grade 2 toxicity. One patient who did not have GU toxicity at baseline developed a grade 3 urethral stricture 2 years after treatment. The CTV in this patient was 9 cc and the tumor fully surrounded the urethra and was partly abutting the internal urinary sphincter. This patient had a D10% urethra of 17.9 Gy, which slightly exceeded the prescribed constraint of 17.7 Gy. For rectal toxicity, no patients developed grade 2 or 3 late toxicity. No patients had grade 2 or 3 late fatigue.

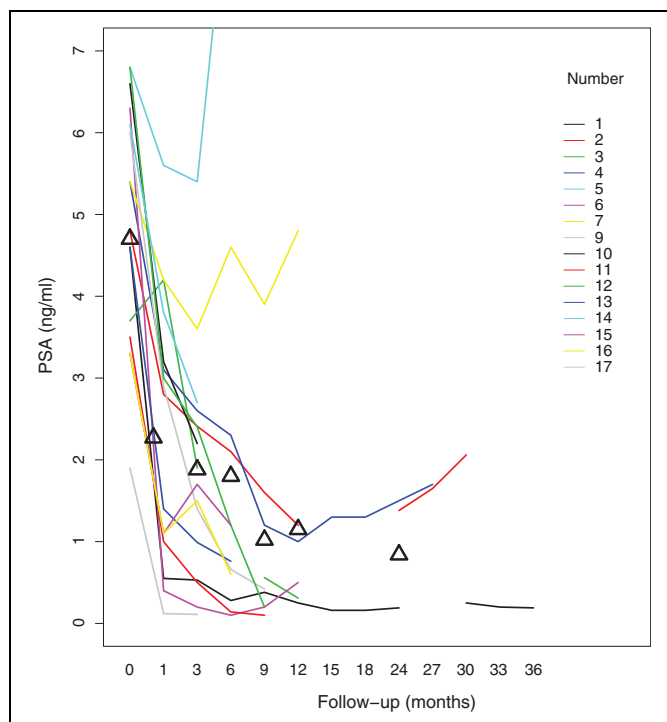

**Figure 2.** Prostate-specific antigen levels, in ng/mL, for all 17 patients after treatment of recurrent prostate cancer.

Among the 6 patients with no ( $n = 5$ ) or grade 1 ( $n = 1$ ) ED at baseline, 1 patient developed grade 3 ED at 6 months, 2 patients grade 2 ED, and 1 patient grade 1 ED. Of the patients

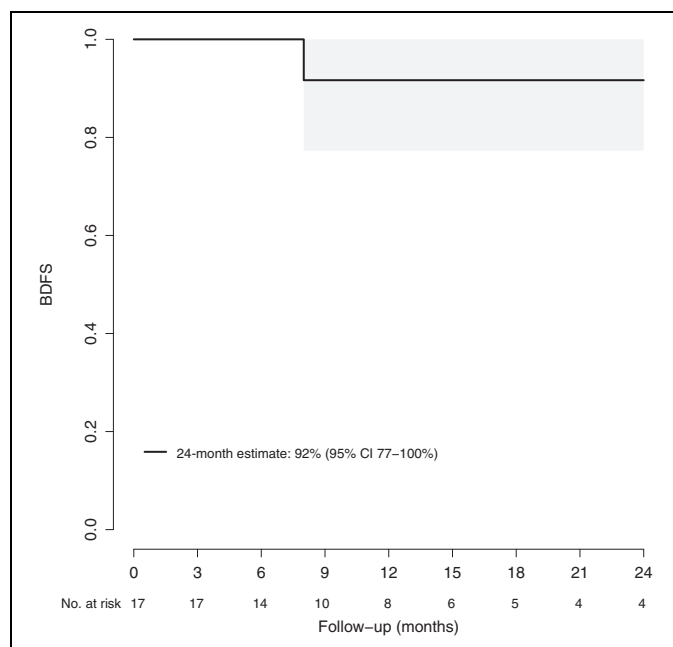

**Figure 3.** Kaplan-Meier estimate of biochemical disease-free survival for 17 men after treatment of recurrent prostate cancer. The gray shading indicates the 95% confidence interval.

with grade 2 (medication-assisted) ED ( $n = 7$ ) or grade 3 ED ( $n = 4$ ) at baseline, 1 patient developed a grade 3 new ED. Furthermore, 2 patients with grade 3 ED showed declines, 1 to grade 2 and 1 to grade 1 ED.

### Dosimetry

Prostate volumes ranged from 15.4 to 42.1 cc with an average of 31.7 cc. The average CTV was 7.4 cc (range 3.2-14.8 cc). A median of 9 catheters were placed (range 6-13).

In 9 patients, the D95 to the CTV was more than 19 Gy. In 8 patients, the delivered dose was less than 19 Gy to spare the OARs and to meet the constraints for rectum and bladder. The urethral constraint ( $D10\% < 17.7$  Gy) was exceeded in 4 patients, with a maximum of 18.2 Gy. The dosimetry results are presented in Table 3.

### Discussion

Magnetic resonance imaging-guided, 19-Gy single-fraction HDR-BT for focal salvage in radiorecurrent prostate cancer was well tolerated with regard to acute toxicity, especially when compared with the results of different whole-gland salvage procedures and techniques described elsewhere.

In our study, acute toxicity was limited and was not severe (grade 3 or higher). The only grade 3 urethral stricture observed in this series occurred 2 years after treatment. Because follow-up in this series was limited to more than 1 year in 8 patients and was more than 2 years in only 4 patients, caution is needed in interpreting these results. A recent study of whole-gland salvage treatment for 33 patients showed a 15% rate of late

grade 3 GU toxicity at 5 years.<sup>11</sup> With a median follow-up time of only 10 months in the current study, extended results are necessary to further assess the frequency of late toxicity. The only grade 3 urethral stricture observed in this series occurred at 2 years after treatment. In that specific case, the tumor completely surrounded the urethra and part of it was against the internal urinary sphincter, which may have prompted this complication. However, other patients with tumors around the urethra, with a comparable dose to the urethra and similar dose gradients, did not experience stricture.

Biochemical outcomes were good, despite the short follow-up time; only 1 patient experienced a PSA recurrence and distant metastases. In that patient, a choline PET scan was obtained before salvage therapy, after which his PSA rose to 15 ng/mL at 9 months (PSA-DT 4 months). This was interpreted as a subclinical metastasis that was not detected on the pretreatment PET. The nodal metastasis after salvage treatment was detected with a PSMA-PET. Still, follow-up should be extended to indicate that our focal salvage approach has at least comparable biochemical outcomes to current whole-gland and other focal salvage modalities. The use of the Phoenix definition in this study can be questioned, as it was not designed for salvage. However, to establish such a definition, large series are required. Also, detection of recurrence by using advancing imaging techniques such as use of Ga-68-PSMA in the current case will enable better exclusion of patients with metastases, which will improve outcome.

A 19-Gy single-fraction dose for salvage has not been previously reported. Single-fraction HDR to 19 Gy has been described for primary whole-gland treatment as a way of excluding interfraction catheter movements in an outpatient setting.<sup>30</sup> At the center of the CTV, especially around the catheters, the delivered dose can be extremely high. Therefore, we believe that the dose to the macroscopic tumor can be expected to have a significant ablative effect. In the patient with the salvage relapse, the interval between primary and salvage treatment was 2.5 years, but the PSA-DT was relatively short at 12.1 months. A short disease-free survival time and short PSA-DT may be predictors of subsequent treatment failure in whole-gland salvage iodine-125 BT,<sup>31</sup> which might explain the early progression in this patient.

Limited literature on the CTV margin to be used in a salvage setting is limited. Baumann *et al*<sup>11</sup> used a margin of 5 mm and found limited toxicity rates. We used the data of Groenendaal *et al*, which described a 5-mm margin to be sufficient for the treatment of primary disease.<sup>32</sup> The currently available whole-gland salvage pathology studies<sup>25,26,33</sup> do not provide data on an appropriate CTV margin.

One other study described MRI (and PET-CT)-guided focal salvage HDR-BT for 2 patients.<sup>34</sup> Those 2 patients experienced no acute or late toxicity at a follow-up time of 6 months. A range of focal salvage techniques has been described, including cryosurgery, iodine-125 BT, and HIFU, with patient numbers ranging from 15 to 91. However, none of these studies used intraoperative MRI guidance, and only a

**Table 2.** Common Terminology Criteria of Adverse Events V4.0 Toxicity Scores

Toxicity and Grade	Baseline (n = 17)	4 weeks (n = 17)	3 months (n = 15)	6 months (n = 16)	12 months (n = 8)	24 months (n = 5)
Urinary						
Grade 0	16	9	10	9	4	3
Grade 1	1	7	3	3	1	1
Grade 2	0	1	2	4	3	0
Grade 3	0	0	0	0	0	1
Rectal						
Grade 0	8	8	6	10	7	4
Grade 1	9	9	9	6	1	1
Grade 2	0	0	0	0	0	0
Grade 3	0	0	0	0	0	0
Erectile dysfunction						
Grade 0	5	3	1	1	1	0
Grade 1	1	2	2	2	0	2
Grade 2	7	9	8	9	2	0
Grade 3	4	3	4	4	5	3
Fatigue						
Grade 0	14	12	11	11	4	2
Grade 1	2	3	2	4	3	2
Grade 2	1	2	2	2	1	1
Grade 3	0	0	0	0	0	0

Numbers are the number of patients in each toxicity grading group. Only the maximum toxicity score per patient is shown. Only 1 patient developed grade 3 genitourinary toxicity, a urethral stricture.

**Table 3.** Treatment Dosimetric Characteristics

Patient Number	Prostate Volume, cc	CTV, cc	No of Catheters Placed	D95 CTV, Gy	Rectum D1 cc, Gy	Bladder D1 cc, Gy	Urethra D10%, Gy
1	28	8.7	12	17.7	10.1	6	18.2
2	42.1	3.7	7	23	7	4	5.9
3	40.5	14.8	12	20	11.7	5.4	15.2
4	28.3	9	9	14.4	4.1	3.9	17.9
5	32.9	7.5	7	19.9	4.7	10.9	15.1
6	32.3	10.7	12	15.2	6.7	9.3	17.6
7	36.2	6.1	10	19.9	10.1	3.6	9
8	22.6	6.9	11	15.8	8.7	3.8	17.8
9	29	6.9	9	21.3	9.3	9	9
10	40.1	4.8	9	17.4	9.1	1.3	15.4
11	28.9	8.3	11	16.6	4.1	7	18.2
12	29.5	7.1	9	18.8	5.4	10.2	17.6
13	31.1	10.7	13	19.2	11.7	5.3	17.2
14	33.5	8.6	9	21.1	8.6	6.5	11.7
15	36.4	5.7	8	21.3	10.4	5.4	12.2
16	15.4	3.2	6	21.2	8.1	4.7	7.2
17	32.5	3.9	6	18.6	10.3	1.8	14.3
AVG	31.7	7.4	Median 9	18.9	8.2	5.8	14.1
SD	6.6	2.9	IQR 8-11	2.4	2.5	2.8	4.2

Abbreviations: AVG, average; CTV, clinical target volume; IQR, interquartile range; SD, standard deviation.

subset used MRI in treatment planning. Biochemical disease-free survival rates range from approximately 50% to 91% at 3 years. Even though rates of severe GU and GI toxicity seem reduced, some significant toxicity has been reported.<sup>35</sup> Our preliminary results compare favorably with results from these

focal salvage modalities in terms of both cancer control and toxicity. In a larger series, it would be interesting to compare patients whose primary treatment was EBRT with those who received BT to clarify toxicity and tumor control after salvage with these different treatments.



This study had some limitations. Patient numbers were small ( $n = 17$ ) and follow-up was limited to a median of  $<1$  year. Larger patient numbers and longer follow-up intervals would enable more reliable assessment of biochemical control and late toxicity. Notably, the only grade 3 urethral toxicity occurred at 2 years after salvage treatment. This study is unique because, unlike most other studies, it was prospective and made use of MRI and PET/CT scans in a novel way. Multiparametric MRI provides optimal visualization of tumor recurrence within the prostate<sup>32,36,37</sup> and facilitates intraoperative visualization of the catheters. An important advantage is the possibility of “dose painting” through regulation of dwell positions and times, thereby further optimizing dose distribution. Especially for single-fraction focal salvage implants, stable catheter positions and a check on anatomic variations during the complete BT procedure are important.<sup>38–40</sup>

## Conclusion

Focal salvage HDR-BT for 17 patients with radiorecurrent prostate cancer showed grade 3 toxicity in only 1 of these patients, and another patient developed a distant nodal metastasis. Whether this treatment option leads to cure in a subset of patients or whether it can successfully postpone ADT needs further investigation.

## Declaration of Conflicting Interests

The author(s) declared no potential conflicts of interest with respect to the research, authorship, and/or publication of this article.

## Funding

The author(s) disclosed the following financial support for the research, authorship, and/or publication of this article: Supported in part by Cancer Center Support (Core) Grants from the US National Cancer Institute, National Institutes of Health, to Dana Farber Cancer Center and The University of Texas MD Anderson Cancer Center.

## References

1. Ward JF, Pagliaro LC, Pisters LL. Salvage therapy for radiorecurrent prostate cancer. *Curr Probl Cancer*. 2008;32(6):242-271.
2. Zumsteg ZS, Spratt DE, Romesser PB, et al. Anatomical patterns of recurrence following biochemical relapse in the dose escalation era of external beam radiotherapy for prostate cancer. *J Urol*. 2015;194(6):1624-1630.
3. Heidenreich A, Aus G, Bolla M, et al. EAU guidelines on prostate cancer. *Eur Urol*. 2008;53(1):68-80.
4. Zelefsky MJ, Kuban DA, Levy LB, et al. Multi-institutional analysis of long-term outcome for stages T1–T2 prostate cancer treated with permanent seed implantation. *Int J Radiat Oncol Biol Phys*. 2007;67(2):327-333.
5. Nguyen PL, Chen MH, D’Amico AV, et al. Magnetic resonance image-guided salvage brachytherapy after radiation in select men who initially presented with favorable-risk prostate cancer: a prospective phase 2 study. *Cancer*. 2007;110(7):1485-1492.
6. Nguyen PL, D’Amico AV, Lee AK, Suh WW. Patient selection, cancer control, and complications after salvage local therapy for postradiation prostate-specific antigen failure, a systematic review of the literature. *Cancer*. 2007;110(7):1417-1428.
7. Moman MR, Van der Poel HG, Battermann JJ, Moerland MA, van Vulpen M. Treatment outcome and toxicity after salvage 125-I implantation for prostate cancer recurrences after primary 125-I implantation and external beam radiotherapy. *Brachytherapy*. 2010;9(2):119-125.
8. Alongi F, De Bari B, Camprostrini F, et al. Salvage therapy of intraprostatic failure after radical external-beam radiotherapy for prostate cancer: a review. *Crit Rev Oncol Hematol*. 2013;88(3):550-563.
9. Peters M, Moman MR, van der Poel HG, et al. Patterns of outcome and toxicity after salvage prostatectomy, salvage cryosurgery and salvage brachytherapy for prostate cancer recurrences after radiation therapy: a multi-center experience and literature review. *World J Urol*. 2013;31(2):403-409.
10. Yamada Y, Kollmeier MA, Pei X, et al. A phase II study of salvage high-dose-rate brachytherapy for the treatment of locally recurrent prostate cancer after definitive external beam radiotherapy. *Brachytherapy*. 2014;13(2):111-116.
11. Baumann BC, Baumann JC, Christodouleas JP, Soffen E. Salvage of locally recurrent prostate cancer after external beam radiation using reduced-dose brachytherapy with neoadjuvant plus adjuvant androgen deprivation. *Brachytherapy*. 2017;16(2):291-298.
12. Tran S, Walker LM, Wassersug RJ, Matthew AG, McLeod DL, Robinson JW. What do Canadian uro-oncologists believe patients should know about androgen deprivation therapy? *J Oncol Pharm Pract*. 2014;20(3):199-209.
13. Heidenreich A, Bastian PJ, Bellmunt J, et al. EAU guidelines on prostate cancer. Part II—treatment of advanced, relapsing, and castration-resistant prostate cancer. *Eur Urol*. 2014;65(2):467-479.
14. Nguyen PL, Alibhai SM, Basaria S, et al. Adverse effects of androgen deprivation therapy and strategies to mitigate them. *Eur Urol*. 2015;67(5):825-836.
15. Haider MA, Chung P, Sweet J, et al. Dynamic contrast-enhanced magnetic resonance imaging for localization of recurrent prostate cancer after external beam radiotherapy. *Int J Radiat Oncol Biol Phys*. 2008;70(2):425-430.
16. Moman MR, van den Berg CA, Boeken Kruger AE, et al. Focal salvage guided by T2 weighted and dynamic contrast enhanced magnetic resonance imaging for prostate cancer recurrences. *Int J Radiat Oncol Biol Phys*. 2010;76(3):741-746.
17. Wang H, Vees H, Miralbell R, et al. 18F-fluorocholine PET-guided target volume delineation techniques for partial prostate re-irradiation in local recurrent prostate cancer. *Radiother Oncol*. 2009;93(2):220-225.
18. Breeuwsma AJ, Pruim J, van den Bergh AC, et al. Detection of local, regional, and distant recurrence in patients with PSA relapse after external-beam radiotherapy using (11)C-choline positron emission tomography. *Int J Radiat Oncol Biol Phys*. 2010;77(1):160-164.
19. Barentsz JO, Richenberg J, Clements R, et al. ESUR prostate MR guidelines 2012. *Eur Radiol*. 2012;22(4):746-757.

20. Umbehre MH, Müntener M, Hany T, Sulser T, Bachmann LM. The role of <sup>11</sup>C-choline and <sup>18</sup>F-fluorocholine positron emission tomography (PET) and PET/CT in prostate cancer: a systematic review and meta-analysis. *Eur Urol*. 2013;64(1):106-117.
21. Jadvar H. PSMA PET in prostate cancer. *J Nucl Med*. 2015;56(8):1131-1132.
22. Rybalov M, Ananias HJ, Hoving HD, van der Poel HG, Rosati S, de Jong IJ. PSMA, EpCAM, VEGF and GRPR as imaging targets in locally recurrent prostate cancer after radiotherapy. *Int J Mol Sci*. 2014;15(4):6046-6061.
23. Morigi JJ, Stricker PD, van Leeuwen PJ, et al. Prospective comparison of <sup>18</sup>F-fluoromethylcholine versus <sup>68</sup>Ga-PSMA PET/CT in prostate cancer patients who have rising PSA after curative treatment and are being considered for targeted therapy. *J Nucl Med*. 2015;56(8):1185-1190.
24. Rai BP, Baum RP, Patel A, et al. The role of positron emission tomography with (68)Gallium (Ga)-labeled prostate-specific membrane antigen (PSMA) in the management of patients with organ-confined and locally advanced prostate cancer prior to radical treatment and after radical prostatectomy. *Urology*. 2016;95:11-15.
25. Cellini N, Morganti AG, Mattiucci GC, et al. Analysis of intra-prostatic failures in patients treated with hormonal therapy and radiotherapy: implications for conformal therapy planning. *Int J Radiat Oncol Biol Phys*. 2002;53(3):595-599.
26. Pucar D, Sella T, Schoder H. The role of imaging in the detection of prostate cancer local recurrence after radiation therapy and surgery. *Curr Opin Urol*. 2008;18(1):87-97.
27. Arrayeh E, Westphalen AC, Kurhanewicz J, et al. Does local recurrence of prostate cancer after radiation therapy occur at the site of primary tumor? Results of a longitudinal MRI and MRSI study. *Int J Radiat Oncol Biol Phys*. 2012;82(5):e787-e793.
28. Hsu CC, Hsu H, Pickett B, et al. Feasibility of MR imaging/MR spectroscopy-planned focal partial salvage permanent prostate implant (PPI) for localized recurrence after initial PPI for prostate cancer. *Int J Radiat Oncol Biol Phys*. 2013;85(2):370-377.
29. Peters M, Maenhout M, van der Voort van Zyp JR, et al. Focal salvage iodine-125 brachytherapy for prostate cancer recurrences after primary radiotherapy: a retrospective study regarding toxicity, biochemical outcome and quality of life. *Radiother Oncol*. 2014;112(1):77-82.
30. Prada PJ, Cardenal J, Blanco AG, et al. High-dose-rate interstitial brachytherapy as monotherapy in one fraction for the treatment of favorable stage prostate cancer: toxicity and long-term biochemical results. *Radiother Oncol*. 2016;119(3):411-416.
31. Peters M, van der Voort van Zyp JR, Moerland MA, et al. Multi-variable model development and internal validation for prostate cancer specific survival and overall survival after whole-gland salvage iodine-125 prostate brachytherapy. *Radiother Oncol*. 2016;119(1):104-110.
32. Groenendaal G, Moman MR, Korporaal JG, et al. Validation of functional imaging with pathology for tumor delineation in the prostate. *Radiother Oncol*. 2010;94(2):145-150.
33. Chopra S, Toi A, Taback N, et al. Pathological predictors for site of local recurrence after radiotherapy for prostate cancer. *Int J Radiat Oncol Biol Phys*. 2012;82(3):e441-e448.
34. Zamboglou C, Rischke HC, Meyer PT, et al. Single fraction multimodal image guided focal salvage high-dose-rate brachytherapy for recurrent prostate cancer. *J Contemp Brachytherapy*. 2016;8(3):241-248.
35. Duijzentkunst DA, Peters M, van der Voort van Zyp JR, Moerland MA, van Vulpen M. Focal salvage therapy for local prostate cancer recurrences after primary radiotherapy: a comprehensive review. *World J Urol*. 2016;34(11):1521-1531.
36. Mason J, Al-Qaisieh B, Bownes P, et al. Multi-parametric MRI-guided focal tumor boost using HDR prostate brachytherapy: a feasibility study. *Brachytherapy*. 2014;13(2):137-145.
37. Groenendaal G, Borren A, Moman MR, et al. Pathologic validation of a model based on diffusion-weighted imaging and dynamic contrast-enhanced magnetic resonance imaging for tumor delineation in the prostate peripheral zone. *Int J Radiat Oncol Biol Phys*. 2012;82(3):e537-e544.
38. Kawakami S, Ishiyama H, Terazaki T, et al. Catheter displacement prior to the delivery of high-dose-rate brachytherapy in the treatment of prostate cancer patients. *J Contemp Brachytherapy*. 2014;6(2):161-166.
39. Beaulieu L, Aubin S, Taschereau R, Pouliot J, Vigneault E. Dosimetric impact of the variation of the prostate volume and shape between pretreatment planning and treatment procedure. *Int J Radiat Oncol Biol Phys*. 2002;53(1):215-221.
40. Kirisits C, Rivard MJ, Baltas D, et al. Review of clinical brachytherapy uncertainties: analysis guidelines of GEC-ESTRO and the AAPM. *Radiother Oncol*. 2014;110(1):199-212.