Check for updates

OPEN ACCESS

EDITED BY Hakim Echchannaoui, Johannes Gutenberg University Mainz, Germany

REVIEWED BY Olga Zimmermannova, Lund University, Sweden Daniel Sasca, Johannes Gutenberg University Mainz, Germany

CORRESPONDENCE Olaf Heidenreich i o.t.heidenreich@ prinsesmaximacentrum.nl Joost B. Koedijk i j.b.koedijk@prinsesmaximacentrum.nl

[†]These authors have contributed equally to this work and share senior authorship

RECEIVED 21 August 2023 ACCEPTED 03 October 2023 PUBLISHED 16 October 2023

CITATION

Koedijk JB, van Beek TB, Vermeulen MA, Kester LA, Schweighart EK, Nierkens S, Belderbos ME, Zwaan CM, Heitink-Pollé KMJ and Heidenreich O (2023) Case Report: Immune dysregulation associated with long-lasting regression of a (pre)leukemic clone. *Front. Immunol.* 14:1280885. doi: 10.3389/fimmu.2023.1280885

COPYRIGHT

© 2023 Koedijk, van Beek, Vermeulen, Kester, Schweighart, Nierkens, Belderbos, Zwaan, Heitink-Pollé and Heidenreich. This is an open-access article distributed under the terms of the Creative Commons Attribution License (CC BY). The use, distribution or reproduction in other forums is permitted, provided the original author(s) and the copyright owner(s) are credited and that the original publication in this journal is cited, in accordance with accepted academic practice. No use, distribution or reproduction is permitted which does not comply with these terms.

Case Report: Immune dysregulation associated with long-lasting regression of a (pre) leukemic clone

Joost B. Koedijk^{1,2*}, Thomas B. van Beek¹, Marijn A. Vermeulen¹, Lennart A. Kester¹, Elizabeth K. Schweighart¹, Stefan Nierkens^{1,3}, Mirjam E. Belderbos¹, C. Michel Zwaan^{1,2†}, Katja M. J. Heitink-Pollé^{1†} and Olaf Heidenreich^{1,4*†}

¹Department of Hemato-Oncology, Princess Máxima Center for Pediatric Oncology, Utrecht, Netherlands, ²Department of Pediatric Oncology, Erasmus Medical Center (MC)/Sophia Children's Hospital, Rotterdam, Netherlands, ³Center for Translational Immunology, University Medical Center Utrecht, Utrecht, Netherlands, ⁴Wolfson Childhood Cancer Research Centre, Newcastle University, Newcastle upon Tyne, United Kingdom

Regression of leukemia in the absence of disease-modifying therapy remains poorly understood, although immunological mechanisms are thought to play a role. Here, we present a unique case of a 17-year-old boy with immune dysregulation and long-lasting regression of a (pre)leukemic clone in the absence of disease-modifying therapy. Using molecular and immunological analyses, we identified bone marrow features associated with disease control and loss thereof. In addition, our case reveals that detection of certain fusion genes with hardly any blasts in the bone marrow may be indicative of an accompanying oncogenic fusion gene, with implications for disease surveillance- and management in future patients.

KEYWORDS

spontaneous remission, acute myeloid leukemia, childhood, immune-mediated, case report

1 Introduction

Over the last two decades, studies in a variety of cancers have shown the potential of immune-mediated approaches to eradicate malignant cells (1, 2). However, not all cancer patients, including those with acute myeloid leukemia (AML), have benefited from this development (3, 4). The development of immunotherapy for this population is mainly hampered by the lack of tumor-specific antigens and the immunologically 'cold' tumor microenvironment (5, 6). Nonetheless, in rare cases, AML can regress in the absence of therapy and many reports have suggested that immunological mechanisms play a role (7). However, detailed immunological analyses at the moment of regression are lacking and therefore, the contribution of the immune system to such regressions remains unknown.

Here, we describe the disease course and molecular- and immunological analyses performed at disease presentation, regression, and development of overt AML in a 17-year-old boy. The presented disease course suggests that the concept of immunoediting, including cancer elimination and immune escape, is applicable to the development of AML, and provides directions for future research (8). In addition, the retrospective identification of the *KMT2A::MLLT10* fusion gene at initial presentation, which was initially not detected by RNA-sequencing, is likely to change disease management in future patients.

2 Case description

A 17-year-old boy without relevant medical history was referred to our center because of pancytopenia, hepatosplenomegaly, and non-remitting fever (\geq 3 weeks). Two weeks prior to fever onset, the patient had experienced a mild COVID-19 infection, which had resolved and for which he tested negative before the fever started. A bone marrow (BM) aspirate showed 21% activated monocytic cells (out of all BM cells; immunophenotype by flow cytometry: CD11b+, CD13+, CD14+, CD16+, CD34-, CD64+, HLA-DR+, IREM2+), neutropenia (<1%), and a prominent lymphocytic infiltrate (70% T cells, 5% B cells; normal immunophenotype), without evidence of leukemic infiltration. Furthermore, a BM (trephine) biopsy indicated hemophagocytosis, in line with the activated monocytic population that was detected (Figures 1A, B). These findings, in combination with increased ferritin- (986 µg/l; normal: 25-250 µg/l) and soluble IL-2 receptor (>55000 pg/ml; normal: 0-3000 pg/ml) blood levels, were compatible with immune dysregulation as seen in macrophage activation syndrome and hemophagocytic lymphohistiocytosis (HLH) (9, 10). Subsequently, a high-resolution CT-scan of the thorax showed two small nodular lesions with ground-glass opacity in the lower right lung, but a bronchoalveolar lavage and other diagnostic tests did not reveal any infectious pathogens (Figure 1C). Therefore, the COVID-19 infection before fever onset and/or a

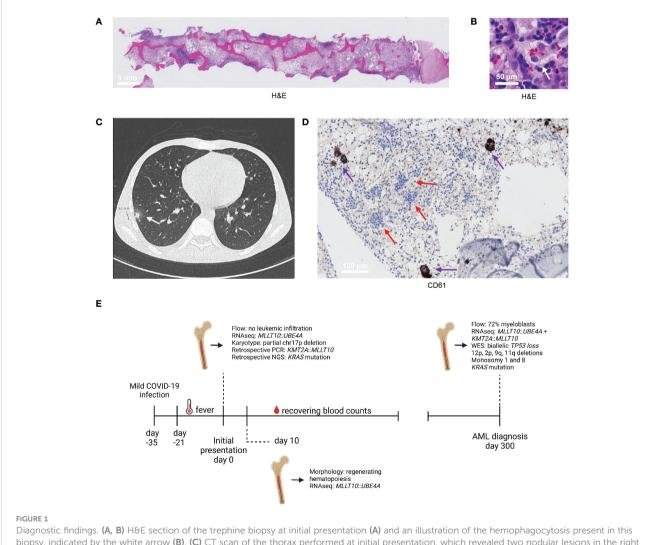

biopsy, indicated by the white arrow (B). (C) CT scan of the thorax performed at initial presentation, which revealed two nodular lesions in the right lung. One nodular lesion with a diameter of 9 mm is shown (white arrow; the other lesion was similar and is not shown). (D) Immunohistochemistry stain of megakaryocytes (CD61, indicated by the purple arrow) in the trephine biopsy collected at 10 days from initial presentation. The clusters with blue cells, indicated by the red arrows, indicate recovering erythropoiesis. (E) Timeline of the most relevant diagnostic findings. possible aspergillus were thought to be the most likely trigger(s) of the immune dysregulation. In the meantime, the boy was given erythrocyte- and thrombocyte transfusions and received empirical antibiotic and antifungal agents.

In the midst of the diagnostic process, a BM aspirate and trephine biopsy were repeated to follow-up on the initial findings (initial presentation +10 days). Fortunately, the BM aspirate and trephine biopsy showed regenerating hematopoiesis (Figure 1D). Furthermore, the monocytic population decreased in abundance, while the lymphoid infiltrate remained extensive. Because of these findings, no treatment for the immune dysregulation was started. Remarkably, routine bulk RNA-sequencing performed on BM aspirate material indicated the presence of a MLLT10::UBE4A fusion gene at initial presentation, albeit only 15 reads were detected. While the KMT2A::MLLT10 fusion gene is common in both acute lymphoblastic leukemia (ALL) and AML, this MLLT10:: UBE4A fusion gene had not been reported at that time (11). In addition, karyotyping revealed a partial deletion of chromosome 17p (TP53) in 1 out of 20 evaluated divisions. However, since there were no indications of oncogenic potential of the MLLT10::UBE4A fusion gene, only 1 out of 20 divisions showing a partial 17pdeletion, no leukemic blasts, and hematopoietic recovery, a waitand-see approach was elected. Over the next weeks, the boy's blood counts recovered to normal levels and the nodular lesions in his right lung decreased in size. He was followed up using differential blood counts every 2-3 months.

Nine months later, symptoms similar to those at initial presentation, apart from the fever, arose. A BM aspirate revealed 72% blasts (flow cytometry-based) with a monocyte-like morphology, but with a more immature immunophenotype compared to initial presentation (CD11b+, CD13+/-, CD14-, CD15+, CD16-, CD33+, CD34-, CD117-, CD123+, HLA-DR+, IREM2+/-). BM RNA-sequencing again revealed the MLLT10:: UBE4A fusion gene, but this time in combination with the KMT2A::MLLT10 fusion gene, and a diagnosis of AML was made. In addition to these fusion genes, biallelic loss of TP53 due to a 17p-deletion and a TP53^{R248W} mutation (VAF: 62%), deletions of 12p (ETV6), 2p (DNMT3A), 11q (including KMT2A exon 10-36), and 9q, monosomy 1 and 8, and a KRAS^{G12C} mutation (VAF: 89%) were identified by whole-exome sequencing. Retrospectively, a PCR and targeted sequencing on the trephine biopsy obtained at initial presentation indicated that the KMT2A::MLLT10 fusion gene and KRAS^{G12C} (VAF: 13%) mutation, respectively, had already been present at that time. Similarly, the detection of the 17p-deletion at AML diagnosis suggests that this alteration had already occurred at initial presentation. The boy received chemotherapy according to the NOPHO-DBH AML-2012 protocol, achieved complete remission, and was transplanted because of high-risk genetics one month ago. A timeline with the most relevant diagnostic findings is presented in Figure 1E.

3 Results and discussion

This case is unique in several ways and provides valuable insights for clinical care and research. Retrospectively, the transcriptional orientation of both the UBE4A and the KMT2A gene suggests that the identified fusion genes were the result of a single event (Figure 2A). The detection of the one but not the other fusion gene at initial presentation may be explained by differences in promotor activity, illustrated by the more than 3-fold higher number of detected reads for MLLT10::UBE4A in comparison to KMT2A::MLLT10 at AML diagnosis (182 versus 48 reads, respectively). In line with the presence of KMT2A::MLLT10 at initial presentation, downstream targets of KMT2Arearrangements such as HOXA9, MEIS1, and PBX3 were upregulated at that time point in comparison to non-leukemic controls (4 pediatric patients with treatment-naïve early-stage rhabdomyosarcoma without malignant BM infiltration; Figure 2B). Accordingly, we postulate that a (pre)leukemic clone was present at that stage, which remained under control for 9 months before it developed into overt AML. Such (pre)leukemic clones may have a normal immunophenotype, complicating their detection using flow cytometry in case of low blast percentages. In future cases where a sole MLLT10::UBE4A fusion gene is detected with a low percentage or without any blasts, our case suggests that one should be aware that a concurrent KMT2A::MLLT10 fusion gene and potentially a (pre)leukemic clone may be present as well. This is of particular relevance since children with KMT2A::MLLT10 AML often show low blast percentages in the BM (12). If the KMT2A::MLLT10 fusion gene is confirmed at disease presentation in cases similar to our patient (e.g., using DNA- and RNA-based PCR or FISH), frequent BM aspirates should be taken to monitor the blast percentage. If an elevated number of blasts is detected, treatment initiation should be considered as AML with defining genetic abnormalities may now be diagnosed with <20% blasts (12).

Furthermore, because of the extensive T cell infiltrate in the trephine biopsies collected at initial presentation and 10 days later, we performed immunogenomic analyses on BM RNA-sequencing data, which revealed a much higher cytolytic activity (geometric mean of GZMA, GZMH, GZMM, PRF1, and GNLY) and estimated abundance of CD8⁺ T cells (estimated using the Tumor Immune Dysfunction and Exclusion-framework) at both initial time points in comparison to when AML was diagnosed, and to non-leukemic controls (Figures 2C-E) (13, 14). Interestingly, the number of MLLT10::UBE4A reads and the expression of well-known KMT2A-related downstream targets decreased at 10 days after initial presentation, while the hematopoietic system showed signs of recovery (Figure 1D; 2B, F). Therefore, we speculate that a specific immune response directed against the (pre)leukemic clone, in addition to the immune dysregulation affecting all blood lineages, was present in our patient. It is possible that the observed immune dysregulation and subsequent regression of the (pre) leukemic clone were related to the prior COVID-19 infection (15). Indeed, immune-inflammatory responses triggered by infectious pathogens may lead to anti-tumor immune responses via cross-reactivity of pathogen-specific T cells (16, 17). Furthermore, COVID-19 may also have acted as an oncolytic virus, resulting in the release of tumor antigens and priming of a tumor-specific immune response (18). Alternatively, leukemias themselves may also trigger such immune-inflammatory responses. For instance, several reports described HLH at disease

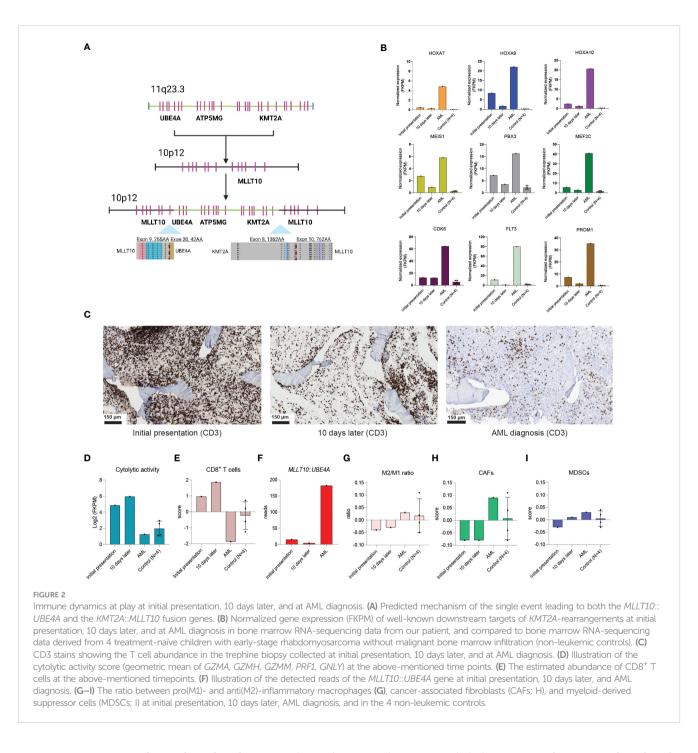

presentation in various hematological malignancies (19, 20). Another study described a case of a 6-year-old girl with HLH that developed AML only 2 months after treatment for HLH was started, further supporting a role for immune-inflammatory processes in keeping (pre)leukemic clones in check (21). Nonetheless, disease control was lost over time. Indeed, despite a still substantial T cell infiltrate, cytolytic activity was markedly reduced at AML diagnosis (Figures 2C, D). Moreover, the estimated abundance of several immunosuppressive cell subsets (M2-/M1-like macrophage ratio, cancer-associated fibroblasts, and myeloid-derived suppressor cells) was increased at AML diagnosis, suggesting that the BM microenvironment had become more immunosuppressive over time (Figures 2G-I) (14). Consequently, we speculate that the additional genetic alterations identified at AML diagnosis led to immune escape of the (pre)leukemic clone (9, 22).

In conclusion, we present a unique case of long-lasting regression of a (pre)leukemic clone in the absence of therapy. Using molecular- and immunological studies, we identified BM features associated with regression suggesting immune-mediated disease control of AML. Accordingly, our case creates an impetus to identify tumor-reactive T cell receptors at the moment of regression, which we were not able to test due to the absence of viable material, since novel T cell receptor therapies for AML are urgently needed for AML. In addition, detection of the *MLLT10*:

UBE4A fusion gene in a patient with a low blast percentage may indicate that a *KMT2A::MLLT10* fusion gene and a pre(leukemic) clone are present as well, with implications for disease management.

4 Patient perspective

This study was approved by the Institutional Review Board of the Princess Máxima Center for Pediatric Oncology (PMCLAB2021.207 & PMCLAB2021.238). Both the involved patient and the non-leukemic controls described in the text provided written consent for banking and research use of the specimens, according to the Declaration of Helsinki. Specifically, the described patient gave consent for publication of his medical history.

Data availability statement

The original contributions presented in the study are included in the article/supplementary materials. Further inquiries can be directed to the corresponding authors.

Ethics statement

The studies involving humans were approved by Institutional Review Board of the Princess Máxima Center for Pediatric Oncology (PMCLAB2021.207 & PMCLAB2021.238). The studies were conducted in accordance with the local legislation and institutional requirements. Written informed consent for participation in this study was provided by the participant/ patient. Written informed consent was obtained from the participant/patient for the publication of this case report.

Author contributions

JK: Conceptualization, Data curation, Formal Analysis, Methodology, Project administration, Writing – original draft. TvB: Formal Analysis, Writing – review & editing. MV: Conceptualization,

References

1. Ribas A, Wolchok JD. Cancer immunotherapy using checkpoint blockade. *Science* (2018) 359(6382):1350–5. doi: 10.1126/science.aar4060

2. June CH, O'Connor RS, Kawalekar OU, Ghassemi S, Milone MC. CAR T cell immunotherapy for human cancer. *Science* (2018) 359(6382):1361-5. doi: 10.1126/ science.aar6711

3. Isidori A, Daver N, Curti A. Editorial: the biological landscape of immunotherapy in AML. Front Oncol (2021) 11:671252. doi: 10.3389/fonc.2021.671252

 Koedijk JB, van der Werf I, Calkoen FG, Nierkens S, Kaspers GJL, Zwaan CM, et al. Paving the way for immunotherapy in pediatric acute myeloid leukemia: current knowledge and the way forward. *Cancers (Basel)* (2021) 13(17):4364. doi: 10.3390/cancers13174364 Data curation, Formal Analysis, Methodology, Writing – review & editing. LK: Data curation, Formal Analysis, Methodology, Writing – review & editing. ES: Data curation, Writing – review & editing. SN: Methodology, Supervision, Writing – review & editing. MB: Conceptualization, Supervision, Writing – review & editing. CZ: Conceptualization, Methodology, Supervision, Writing – review & editing. KH-P: Conceptualization, Methodology, Supervision, Writing – review & editing. Writing – review & editing.

Funding

The author(s) declare financial support was received for the research, authorship, and/or publication of this article. This work was in part supported by a KIKA grant (329) to OH.

Acknowledgments

We thank the patient for his consent for publication and Anja de Jong for interpretation of flow cytometry results. In addition, we thank Dr. Maaike Luesink and Dr. Bianca Goemans for discussions regarding the management of future patients. Figures 1E and 2A were created using BioRender.com.

Conflict of interest

The authors declare that the research was conducted in the absence of any commercial or financial relationships that could be construed as a potential conflict of interest.

Publisher's note

All claims expressed in this article are solely those of the authors and do not necessarily represent those of their affiliated organizations, or those of the publisher, the editors and the reviewers. Any product that may be evaluated in this article, or claim that may be made by its manufacturer, is not guaranteed or endorsed by the publisher.

5. Daver N, Alotaibi AS, Bücklein V, Subklewe M. T-cell-based immunotherapy of acute myeloid leukemia: current concepts and future developments. *Leukemia* (2021) 35(7):1843–63. doi: 10.1038/s41375-021-01253-x

6. Khaldoyanidi S, Nagorsen D, Stein A, Ossenkoppele G, Subklewe M. Immune biology of acute myeloid leukemia: implications for immunotherapy. *J Clin Oncol* (2021) 39(5):419–32. doi: 10.1200/JCO.20.00475

7. Rashidi A, Fisher SI. Spontaneous remission of acute myeloid leukemia. *Leuk Lymphoma* (2015) 56(6):1727–34. doi: 10.3109/10428194.2014.970545

8. Dunn GP, Old LJ, Schreiber RD. The three Es of cancer immunoediting. Annu Rev Immunol (2004) 22:329–60. doi: 10.1146/annurev.immunol.22.012703.104803

9. Ravelli A, Davi S, Minoia F, Martini A, Cron RQ. Macrophage activation syndrome. Hematol Oncol Clin North Am (2015) 29(5):927-41. doi: 10.1016/j.hoc.2015.06.010

10. Henter JI, Horne A, Aricó M, Egeler RM, Filipovich AH, Imashuku S, et al. HLH-2004: Diagnostic and therapeutic guidelines for hemophagocytic lymphohistiocytosis. *Pediatr Blood Cancer* (2007) 48(2):124–31. doi: 10.1002/pbc.21039

11. Meyer C, Burmeister T, Gröger D, Tsaur G, FeChina L, Renneville A, et al. The MLL recombinome of acute leukemias in 2017. *Leukemia* (2018) 32(2):273-84. doi: 10.1038/leu.2017.213

12. Khoury JD, Solary E, Abla O, Akkari Y, Alaggio R, Apperley JF, et al. The 5th edition of the world health organization classification of haematolymphoid tumours: myeloid and histiocytic/dendritic neoplasms. *Leukemia* (2022) 36(7):1703–19. doi: 10.1038/s41375-022-01613-1

13. Dufva O, Pölönen P, Brück O, Keränen MAI, Klievink J, Methonen J, et al. Immunogenomic landscape of hematological Malignancies. *Cancer Cell* (2020) 38 (3):380–399.e13. doi: 10.1016/j.ccell.2020.06.002

14. Jiang P, Gu S, Pan D, Fu J, Sahu A, Hu X, et al. Signatures of T cell dysfunction and exclusion predict cancer immunotherapy response. *Nat Med* (2018) 24(10):1550–8. doi: 10.1038/s41591-018-0136-1

15. Kandeel EZ, Refaat L, Abdel-Fatah R, Samra M, Bayoumi A, Abdellateif MS, et al. Could COVID-19 induce remission of acute leukemia? *Hematology* (2021) 26 (1):870–3. doi: 10.1080/16078454.2021.1992117

16. Buckner TW, Dunphy C, Fedoriw YD, van Deventer HW, Foster MC, Richards KL, et al. Complete spontaneous remission of diffuse large B-cell lymphoma of the

maxillary sinus after concurrent infections. *Clin Lymphoma Myeloma Leuk* (2012) 12 (6):455–8. doi: 10.1016/j.clml.2012.06.007

17. Burrows SR, Silins SL, Khanna R, Burrows JM, Rischmueller M, McCluskey J, et al. Cross-reactive memory T cells for Epstein-Barr virus augment the alloresponse to common human leukocyte antigens: degenerate recognition of major histocompatibility complex-bound peptide by T cells and its role in alloreactivity. *Eur J Immunol* (1997) 27(7):1726–36. doi: 10.1002/eji.1830270720

18. Lawler SE, Speranza MC, Cho CF, Chiocca EA. Oncolytic viruses in cancer treatment: A review. JAMA Oncol (2017) 3(6):841-9. doi: 10.1001/jamaoncol.2016.2064

19. O'Brien MM, Lee-Kim Y, George TI, McClain KL, Twist CJ, Jeng M. Precursor B-cell acute lymphoblastic leukemia presenting with hemophagocytic lymphohistiocytosis. *Pediatr Blood Cancer* (2008) 50(2):381–3. doi: 10.1002/pbc.20950

20. Aouba A, Lambotte O, Vasiliu V, Divine M, Valensi F, Varet B, et al. Hemophagocytic syndrome as a presenting sign of transformation of smoldering to acute adult T-cell leukemia/lymphoma: efficacy of anti-retroviral and interferon therapy. *Am J Hematol* (2004) 76(2):187–9. doi: 10.1002/ajh.20065

21. Akyay A, Celkan T, Iskender G, Tükün A, Ogan C, Olcay L. Two acute myeloblastic leukemia cases concomitant with hemophagocytic lymphohistiocytosis and review of the literature. *Ann Clin Lab Sci* (2013) 43(1):85–90.

22. Austin RJ, Straube J, Halder R, Janardhanan Y, Bruedigam C, Witkowski M, et al. Oncogenic drivers dictate immune control of acute myeloid leukemia. *Nat Commun* (2023) 14(1):2155. doi: 10.1038/s41467-023-37592-9